RESEARCH

Open Access



Functional benefits of the double flap technique after proximal gastrectomy for gastric cancer

Zenichiro Saze^{*}, Koji Kase, Hiroshi Nakano, Naoto Yamauchi, Akinao Kaneta, Yohei Watanabe, Hiroyuki Hanayama, Suguru Hayase, Tomoyuki Momma and Koji Kono

Abstract

Background: Proximal gastrectomy is a widely performed procedure that has become more common with an increasing number of proximal gastric cancer cases. Several types of reconstructive procedures after proximal gastrectomy have been developed, and it remains controversial which procedure is the most advantageous with regard to the preservation of postoperative gastric stump function and nutritional status. In the present study, we retrospectively analyzed reconstructive procedures in a consecutive case series for proximal gastrectomy, primarily focusing on postoperative body weight maintenance, nutritional status, and gastric remnant functional preservation.

Methods: We enrolled 69 patients who had undergone proximal gastrectomy for gastric cancer in our institute between 2005 and 2020. Short-term complications, preservation of gastric remnant functions, nutritional status, and post-operative weight changes were compared.

Results: After proximal gastrectomy, the numbers of patients who underwent direct esophago-gastrostomy, jejunal interposition, double tract reconstruction, and the double flap technique were 9, 10, 14, and 36, respectively. The patients in whom the double flap technique was performed suffered no reflux esophagitis after surgery. Prevalence of gastric residual at 12 months after surgery was lowest in the double flap technique group. Moreover, the double flap technique group had a better tendency regarding post-operative changes of serum albumin ratios. Furthermore, the post-operative body weight change ratio of the double flap technique group was smallest among all groups and was significantly better than that of the double tract group.

Conclusions: The double flap technique after proximal gastrectomy was considered the most effective technique for reconstruction which leads to better bodyweight maintenance, and results in less reflux esophagitis.

Keywords: Gastrointestinal, Laparoscopy, Nutrition, Stomach, Oncology

Background

Even though the number of patients with gastric cancer has been decreasing, the incidence of proximal gastric cancer has been increasing worldwide [1-6]. Total gastrectomy is typically performed for most of cases

*Correspondence: z-saze@fmu.ac.jp Department of Gastrointestinal Tract Surgery, Fukushima Medical University, Hikarigaoka, Fukushima-shi, Fukushima 960-1295, Japan



of gastric cancer located in upper third of the stomach [7-11], since most of such cases are already at an advanced stage when detected, and therefore have poor prognosis [10, 12]. However, early stage proximal gastric cancer has been increasingly reported recent years in Japan and South Korea [13, 14], and it has been reported that prognosis after proximal gastrectomy is oncologically similar to that of total gastrectomy [15, 16], and it was shown that proximal gastrectomy with

© The Author(s) 2021. Open Access This article is licensed under a Creative Commons Attribution 4.0 International License, which permits use, sharing, adaptation, distribution and reproduction in any medium or format, as long as you give appropriate credit to the original author(s) and the source, provide a link to the Creative Commons licence, and indicate if changes were made. The images or other third party material in this article are included in the article's Creative Commons licence, unless indicated otherwise in a credit line to the material. If material is not included in the article's Creative Commons licence and your intended use is not permitted by statutory regulation or exceeds the permitted use, you will need to obtain permission directly from the copyright holder. To view a copy of this licence, visit http://creativecommons.org/licenses/by/4.0/. The Creative Commons Public Domain Dedication waiver (http://creativecommons.org/publicdomain/zero/1.0/) applies to the data made available in this article, unless otherwise stated in a credit line to the data.

supra-pancreatic lymph node dissection has a favorable long-term outcome in Japan [13]. As a result, the number of patients undergoing proximal gastrectomy has been increasing in Japan. In addition, the nutritional benefits of proximal gastrectomy compared with that of total gastrectomy were recently reported [17-20]. However, in terms of quality of life(QOL) after surgery, it has been reported that patients who undergo proximal gastrectomy frequently experience regurgitation and heart burn, thus impairing their QOL [21-23]. To improve this problem, several types of reconstruction procedures after proximal gastrectomy have been developed to prevent regurgitation, such as jejunal interposition [24–26], jejunal pouch reconstruction [27, 28], gastric tube reconstruction [29], esophagogastrostomy with fundoplication [23, 30], double tract reconstruction [18-20, 31], and double flap technique [32–34]. Particularly, the double flap technique was first introduced in 2001 by Kamikawa et al. as a reconstructive procedure which is significantly effective in preventing regurgitation after proximal gastrectomy [32]. This technique is an esophago-gastrostomy procedure, which can prevent regurgitation by developing "new cardia" because of buried esophagus in the anterior gastric wall by sero-muscular flaps. However, it is unclear whether the double flap technique has advantages in terms of postoperative nutritional status and postoperative gastric remnant functional preservation as long-term effects. Therefore, in the current study, we retrospectively conducted a comparative analysis of reconstructive procedures after proximal gastrectomy for gastric cancer.

Methods

Patients

Patients with gastric cancers who had undergone proximal gastrectomy between January 2005 and June 2020 at the Department of Gastrointestinal Tract Surgery, Fukushima Medical University Hospital, were enrolled in the study. All patients were preoperatively diagnosed as having gastric cancer at our institution. In all cases, the tumors were located in upper third of the stomach, and it was suggested that at least one-half of the stomach could be preserved preoperatively. Patients who underwent proximal gastrectomy with lower esophageal resection and intra-mediastinal anastomosis were excluded. The clinical and pathological data were retrospectively collected from medical records, with the last follow-up conducted in Aug 2021. These data included age, gender, body weight, hematological examination, tumor location, tumor depth, lymph nodes metastasis,

and TNM classification (8th edition). Treatment was performed after obtaining written informed consent.

Surgical procedures of proximal gastrectomy and reconstructive procedures

Proximal gastrectomy was performed under open abdominal surgery, hand assisted laparoscopic surgery (HALS), laparoscopic surgery, or robotic assisted laparoscopic surgery. D1 or D1+lymph node dissection according to the Japanese gastric cancer treatment guidelines 2018 (5th edition) [35] was performed. Reconstruction was performed via direct esophago-gastrostomy (DEG), jejunal interposition (JIP), double tract reconstruction (DTR), or double flap technique (DFT) at the physician's discretion. Each reconstruction procedure is summarized as follows. DEG: Esophago-gastrostomy was performed using a circular stapler inserted from a small incision in the anterior wall in the gastric remnant. The incision was then closed using absorbable sutures. Fundoplication was performed in some cases. JIP: The divided jejunum was brought up via the retro-colic route and anastomosed side-to-end with the esophagus using a circular stapler, then anastomosed end-to-side with the remaining stomach by hand-stitch. DTR: Esophago-jejunostomy and jejuno-gastrostomy were anastomosed sideby-side using a linear stapler, then the entry hole of the stapler was closed using sutures. DFT: Gastric sero-muscular flaps were prepared extra-corporeally. Then, posterior wall of full-thickness esophagus and gastric mucosa were sewn together using running sutures, and the anterior walls were sewn by layer to layer running suture or Gambee's interrupted suture. Finally, esophago-gastrostomy was wrapped with bilateral gastric sero-muscular flaps.

Evaluation method

After surgery, the patients were followed up at our outpatient clinic every 3 months for the first and second years after surgery, and every 6 months for a further three years. Albumin, hemoglobin, and lymphocyte count at the 3, 6, and 12 month follow-ups were evaluated. Body weight was evaluated until the 36 month followups. Endoscopic examination was performed annually; however, when anastomotic stenosis was suspected, an endoscopic examination was performed and bougienage therapy was performed if necessary.

Statistical analysis

Data were analyzed using the SPSS statistical software program version 27.0 for Mac (SPSS Inc., Chicago, Ill., USA). Continuous variables were analyzed using Student's *t* test (2-sided test). The χ^2 test with the Yates' correction for 2 × 2 tables were used to compare

categorized data. The one-way analysis of variance (ANOVA) was used to determine whether there were any statistically significant differences between the means of three or more independent groups, and the Bonferroni correction was used for post-hoc analysis. In addition, multivariate binary logistic regression analysis with corresponding odds ratios (OR) and 95% confidence intervals (CI) was performed to identify independent risk factors for a post-operative weight loss rate of>12% at the 12 month follow-up. In this study, we set the cut-off value for postoperative body weight loss at 12%, since it is reported that patients with postoperative body weight loss > 12% have significantly poorer disease-free survivals than patients with body weight loss of less than 12% [36]. Values of p < 0.05 were considered statistically significant.

Results

Patient demographics

Sixty-nine patients who underwent proximal gastrectomy were enrolled. The mean age of the patients was 70.0 (range 43-94) years old, and there were 53 men (76.8%). Fourteen patients had advanced cancer (pT1a, 11; pT1b, 44; pT2, 9; pT3, 3; and pT4a, 2), although all cases were pre-operatively diagnosed as early gastric cancer. Nodal metastases were observed in five patients (N1, 4; and N2, 1). No distant metastasis was observed. All operations were undertaken with curative intent. Nineteen patients underwent open proximal gastrectomy, one patient underwent hand-assisted laparoscopic proximal gastrectomy, 36 patients had laparoscopic proximal gastrectomy, and 13 cases had robot-assisted proximal gastrectomy. Decisions on which approach was taken depended on the physician's discretion. The patient characteristics are shown in Table 1, and there were no statistically significant differences among the groups preoperatively.

Surgical background and post-operative course

Table 2 shows the surgical characteristics and postoperative courses of each reconstruction. The frequency of D1+lymph node dissection in DFT group was significantly higher than those in the other groups. Most cases of DEG and JIP were performed via open laparotomy; in contrast, all cases of DTR were performed via laparoscopic surgery, and robotic surgery was only performed in the DFT group. Pathological depth of tumor invasion, lymph node metastasis, and pathological stage were not significantly different between the groups. The hospital stay length of the DFT group was the shortest, and significantly shorter than those of the DEG and JIP groups (p < 0.001, p = 0.014, data not shown in Table 2). Post-operative short-term complications including anastomotic leakage and pancreatic fistula did not significantly differ among the groups. No surgical death was observed in any of the groups. Comparison of long-term complications revealed no significant differences among the groups regarding the rate of anastomotic stenosis, as shown in Table 2. Although ratios of suffering reflux gastritis above grade A in Los Angeles classification after surgery between each reconstruction group were not significantly different, only DFT cases had no reflux esophagitis and the ratio of the administration of proton pump inhibitors of DFT was only 16.7%. Moreover, the DFT group had the lowest rate of gastric residual according to observations made using a post-operative upper gastrointestinal endoscope.

Indicators of post-operative nutritional status changes

Table 3 shows post-operative indicators of nutritional status changes. Changes in serum albumin ratios at the 6and 12-month follow-ups showed significant differences among the reconstructive groups, and the DFT group had better tendency in serum albumin ratio. Hemoglobin ratios and lymphocyte count ratios did not significantly differ among the groups.

	DEG (N = 9)	JIP (N = 10)	DTR (N = 14)	DFT (N = 36)	p-value
Age, y, median (median, range)	74.33, 64–94	71.5, 58–81	72.0, 43–83	70.1, 56–82	0.196
Gender (%)					0.473
Male	8 (88.9%)	8 (80.0%)	12 (85.7%)	25 (69.4%)	
Female	1 (11.1%)	2 (20.0%)	2 (14.3%)	11 (30.6%)	
BMIª, kg/m2 (median, range)	22.3, 20.5–32.3	21.7, 19.3–28.8	22.5, 19.0–31.9	23.1, 17.3–29.7	0.764
Albumin, g/dl (median, range)	4.0, 3.3-4.6	3.9, 3.4–4.6	4.4, 3.6-4.8	4.1, 3.0-4.6	0.084
Hemoglobin, g/dl (median, range)	13.2, 10.7–14.6	12.8, 11.7–14.9	13.7, 9.2–15.3	13.2, 8.6–15.5	0.852
Lymphocytes count, $\times 10^2$ /µL (median, range)	15.5, 11.8–29.1	16.1, 14.1–22.7	15.6, 11.5–31.2	15.2, 2.5–23.8	0.235

Table.1 Preoperative patient characteristics

There were no statistically significant differences among the groups

^a Body Mass Index

Table.2 Operative results and post-operative courses

Extent of dissection (%)					
D1	5 (55.6%)	4 (40.0%)	4 (28.6%)	3 (8.3%)	< 0.001*
D1+	4 (44.4%)	6 (60.0%)	10 (71.4%)	33 (91.7%)	
Approach					
Open laparotomy	6 (66.7%)	10 (100%)	0 (0%)	3 (8.3%)	< 0.001*
HALS	1 (11.1%)	0 (0%)	0 (0%)	0 (0%)	
Laparoscopy	2 (22.2%)	0 (0%)	14 (100%)	20 (55.6%)	
Robotic laparoscopy	0 (0%)	0 (0%)	0 (0%)	13 (36.1%)	
Depth of invasion (%)					
T1a	2 (22.2%)	0 (0%)	4 (28.6%)	5 (13.9%)	0.446
T1b	5 (55.6%)	9 (90.0%)	8 (57.1%)	22 (61.1%)	
Τ2	0 (0%)	1 (10.0%)	1 (7.1%)	7 (19.4%)	
Т3	1(11.1%)	0 (0%)	1 (7.1%)	1 (2.8%)	
T4a	1 (11.1%)	0 (0%)	0 (0%)	1 (2.8%)	
Lymph node metastasis					
NO	9 (100.0%)	10 (100.0%)	12 (85.7%)	33 (91.7%)	0.462
N1	0 (0%)	0 (0%)	1 (7.1%)	3 (8.3%)	
N2	0 (0%)	0 (0%)	1 (7.1%)	0 (0%)	
Pathological Stage(UICC 7th)					
IA	7 (77.8%)	9 (90.0%)	11(78.6%)	26 (72.2%)	0.590
IB	0 (0%)	1 (10.0%)	1 (7.1%)	8 (22.2%)	
IIA	1 (11.1%)	0 (0%)	1 (7.1%)	1 (2.8%)	
IIB	1 (11.1%)	0 (0%)	1 (7.1%)	1 (2.8%)	
Hospital stay (days, mean \pm SD)	18.1 ± 5.8	15.2 ± 5.6	12.2 ± 3.6	10.5 ± 3.3	< 0.001*
Short-term complications					
CDª grade II					
lleus	0 (0%)	0 (0%)	1 (7.1%)	3 (8.3%)	0.650
Pneumonia	0 (0%)	0 (0%)	1 (7.1%)	0 (0%)	0.263
Postoperative hemorrhage (%)	1 (11.1%)	1 (10%)	0 (0%)	1 (2.8%)	0.456
Anastomotic leakage	0 (0%)	0 (0%)	0 (0%)	1 (2.8%)	0.818
Pancreatic fistula	0 (0%)	0 (0%)	1 (7.1%)	1 (2.8%)	0.690
Long-term complications					
Anastomotic stenosis ^b	1 (11.1%)	1 (10%)	3 (21.4%)	3 (8.3%)	0.935
Reflux esophagitis ^c	2 (22.2%)	1 (10%)	3 (21.4%)	0 (0%)	0.203
Gastric residual ^d	3 (33.3%)	7 (70%)	2 (14.3%)	5 (13.9%)	0.017*
PPI ^e administration	8 (88.9%)	5 (50%)	2 (14.3%)	6 (16.7%)	< 0.001

Hospital stay in the DFT group was the shortest, and was significantly shorter than those in the DEG and JIP groups. A comparison of long-term complications showed no significant differences regarding rate of anastomotic stenosis. Reflux esophagitis did not occur in the DFT group, which also had the least frequent gastric residual

^a Clavien–Dindo classification

^b Anastomotic stenosis which required balloon dilatation

 $^{\rm c}$ Reflux esophagitis grade \geq A in Los Angeles classification

^d Gastric residual observed by endoscopy at 1 year after surgery

^e Post-operative proton pump inhibitor administration

* Statistically significant

Post-operative body weight changes

Figure 1 shows body weight changes over the first 36 months following proximal gastrectomy in each reconstruction group. The one-way ANOVA detected

significant differences among the groups at the 3, 6, and 12 month follow-ups (p = 0.001, 0.002, and 0.022, respectively) and the DFT group had the most favorable results. In addition, multiple comparisons showed that the body

p-value

DFT (N = 36)

	Period	DEG (N = 9)	JIP (N = 10)	DTR (N = 14)	DFT (N = 36)	p-value
Albumin change	3 mths	89.5±8.1	98.0 ± 10.4	92.7 ± 6.7	97.2±9.4	0.134
	6 mths	89 ± 9.9	103.1 ± 10.2	93.9 ± 11.0	100.1 ± 11.6	0.041*
	12 mths	94.2 ± 5.5	106.8 ± 12.2	97.4 ± 5.3	100.2 ± 9.1	0.037*
Hemoglobin change	3 mths	94.3 ± 6.4	90.7 ± 9.2	91.43 ± 6.6	103.9 ± 48.9	0.655
	6 mths	88.4 ± 3.2	89.7 ± 10.6	92.7 ± 6.2	105.5 ± 54.3	0.636
	12 mths	94.8 ± 7.0	92.4 ± 8.6	92.5 ± 5.8	98.2 ± 9.5	0.172
Lymphocyte count change	3 mths	69.6 ± 14.0	88.5 ± 28.6	87 ± 28.3	118.1 ± 51.0	0.107
	6 mths	61.6 ± 39.1	79.8 ± 25.4	90.8 ± 26.1	121.8 ± 69.6	0.183
	12 mths	67.2 ± 4.6	100.8 ± 48.1	103 ± 39.0	125.2 ± 88.9	0.583

Table.3 Post-operative indicators of nutritional status changes

Values are percentage of post-operative to the pre-operative (mean \pm SD)

Changes in serum albumin ratios showed that the DFT group has better tendency in serum albumin ratios. Hemoglobin ratios, and lymphocyte count ratios were not significantly different among the groups

*Statistically significant

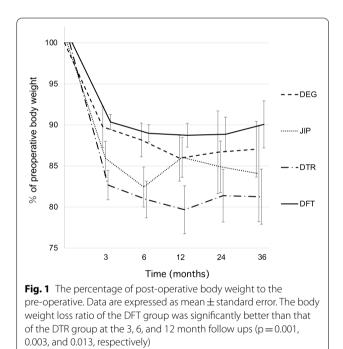

weight loss ratio in the DFT group was significantly better than that in the DTR group at 3, 6, and 12 month follow-ups (p=0.001, 0.003, and 0.013, respectively). Furthermore, multivariate analysis revealed that performing a reconstruction method other than DFT was an independent risk factor of a post-operative weight loss rate of > 12% at the 12 month follow-up (Table 4).

Discussion

In the present study, we retrospectively analyzed our consecutive case series for proximal gastrectomy, with particular focus on postoperative body weight **Table.4** Multivariate analysis for risk of post-operative weightloss rate above 12% at 1-year after surgery

Variables	OR	95% CI	p value
Age < 70	0.536	0.148-1.943	0.343
Male	1.884	0.376-9.452	0.441
Pre-operative BMI ^a < 22	2.925	0.724-11.823	0.132
Laparotomy and HALS ^b	4.319	0.708–26.355	0.113
D1 + Lymph node dissection	2.85	0.456–17.816	0.263
Short-term complication ^c	4.484	0.274–73.37	0.293
Reconstruction with other than DFT ^d	6.037	1.226–29.732	0.027*

Multivariate analysis revealed that using a reconstruction method other than DFT was an independent risk factor for a post-operative weight loss rate of > 12% at 12 months after surgery

^b Hand Assisted Laparoscopic Surgery

^c Complications grade II or above in Clavien–Dindo classification

^d Double Flap Technique

* Statistically significant

maintenance, nutritional status, and gastric remnant functional preservation. We found that DFT is the most effective reconstructive procedure to prevent reflux esophagitis, since reflux esophagitis did not occur in any patients in the DFT group, whereas it did occur in the other groups. Moreover, we showed that the rate of anastomotic stenosis after DFT (8.3%) was less frequent in comparison to other reconstruction procedures. However, care should be taken when interpreting the anastomotic stenosis date. It is generally accepted that a circular stapler is widely used for esophago-jejunostomy [37–39], and the stricture rate of stapler anastomosis has been reported to be high compared to that of hand-sewn anastomosis [40–42]. Since esophago-gastrostomy in DFT is performed by hand-sewn sutures, it

^a Body Mass Index

makes anastomosis soft and flexible, and can prevents anastomotic stenosis [43]. In other words, the low anastomotic stenosis rate in DFT may be due to hand-sewn anastomosis, not the DFT procedure itself. The rate of anastomotic stenosis after DFT has been reported to be 5.5-9% [34, 43, 44], and was 8.3% in the present study. Therefore, we still need to improve and modify the DFT procedure to the point where it can prevent anastomotic stenosis more completely. At our institution, we currently employ Gambee's method for suturing the anterior wall of esophago-gastrostomy in the DFT reconstruction, instead of using a layer-to-layer running suture. Moreover, there are some reports that DFT was performed via laparoscopic surgery, which may be more beneficial to the patient because it is a minimally invasive procedure [17, 34]. However, laparoscopic DFT is cumbersome due to restriction of movement; surgeons therefore need to be particularly skilled in laparoscopic suturing. However, this issue may be resolved by robotic surgery [45]. In the present study, robotic-assisted DFT was performed in 13 cases, with favorable results.

In the current study, we showed that employing the double flap technique for reconstruction after proximal gastrectomy has the most favorable outcome with regard to post-operative body weight loss. We believe that one possible reason for it is that regurgitation occurs less frequently, possibly leading to better food intake. On the other hand, DTR is the worst of body weight loss. DTR contains Roux-en Y reconstruction as part of it, ingested food may solely pass through the jejunum and small amount of food may enter the gastric remnant, possibly resulting in the worst body weight loss. Unfortunately, we were not able to show a solid advantage of DFT in postoperative nutritional status within hematological examination compared to other reconstructive procedures, although there was minor advantage in DFT group for albumin change.

Although the present study has provided some important information for clinical practice, it has some limitations. In particular, this was a retrospective study with a relatively small sample size from a single institution. Further accumulation of cases is required. Second, the study may have biases. We did not evaluate the size of the gastric remnant, which may affect post-operative body weight loss and nutritional status. Other biases are the follows. This study contains long period of cases. DFT were performed in recent years and various surgical outcomes can be affected by progresses in surgical devices or techniques like laparoscopic surgery and robotic surgery. In addition, reconstruction was selected by physician's choice, which may be another potential bias.

Conclusions

We here demonstrated the advantages of DFT after proximal gastrectomy for gastric cancer. DFT markedly decreased the risk of post-operative body weight loss and reflux esophagitis in comparison with other reconstructive procedures for proximal gastrectomy.

Abbreviations

HALS: Hand assisted laparoscopic surgery; DEG: Direct esophago-gastrostomy; JIP: Jejunal interposition; DTR: Double tract reconstruction; DFT: Double flap technique; ANOVA: Analysis of variance; OR: Odds ratios; QOL: Quality of life.

Acknowledgements

Not applicable.

Authors' contributions

ZS was a major contributor in writing the manuscript. ZS, KK, HN, NY, AK, YW, HH, SH, and TM were involved in study design and data interpretation and performed operations. ZS and KK were involved in the data analysis. All authors read and approved the final manuscript.

Funding

This research did not receive any specific grant from funding agencies in the public, commercial, or not-for-profit sectors.

Availability of data and materials

The datasets used and/or analyzed during the current study are available from the corresponding author on reasonable request.

Declarations

Ethics approval and consent to participate

The study was conducted in accordance with the Declaration of Helsinki and was approved by the Institutional Review Board of Fukushima Medical University (Approval Number: 30127).

Consent for publication

Not applicable.

Competing interests

The authors declare that they have no competing interests.

Received: 1 June 2021 Accepted: 28 October 2021 Published online: 05 November 2021

References

- Borch K, Jönsson B, Tarpila E, Franzén T, Berglund J, Kullman E, et al. Changing pattern of histological type, location, stage and outcome of surgical treatment of gastric carcinoma. Br J Surg. 2000;87(5):618–26.
- Deans C, Yeo MS, Soe MY, Shabbir A, Ti TK, So JB. Cancer of the gastric cardia is rising in incidence in an Asian population and is associated with adverse outcome. World J Surg. 2011;35(3):617–24.
- Carr JS, Zafar SF, Saba N, Khuri FR, El-Rayes BF. Risk factors for rising incidence of esophageal and gastric cardia adenocarcinoma. J Gastrointest Cancer. 2013;44(2):143–51.
- Brown LM, Devesa SS. Epidemiologic trends in esophageal and gastric cancer in the United States. Surg Oncol Clin N Am. 2002;11(2):235–56.
- Blot WJ, Devesa SS, Kneller RW, Fraumeni JF. Rising incidence of adenocarcinoma of the esophagus and nGastric cardia. JAMA. 1991;265(10):1287–9.
- Powell J, McConkey CC. The rising trend in oesophageal adenocarcinoma and gastric cardia. Eur J Cancer Prev. 1992;1(3):265–9.

- Papachristou DN, Fortner JG. Adenocarcinoma of the gastric cardia. The choice of gastrectomy. Ann Surg. 1980;192(1):58–64.
- Siewert JR, Böttcher K, Stein HJ, Roder JD, Busch R. Problem of proximal third gastric carcinoma. World J Surg. 1995;19(4):523–31.
- Stipa S, Di Giorgio A, Ferri M. Surgical treatment of adenocarcinoma of the cardia. Surgery. 1992;111(4):386–93.
- Harrison LE, Karpeh MS, Brennan MF. Proximal gastric cancers resected via a transabdominal-only approach: Results and comparisons to distal adenocarcinoma of the stomach. Ann Surg. 1997;225(6):678–85.
- Kim JH, Park SS, Kim J, Boo YJ, Kim SJ, Mok YJ, et al. Surgical outcomes for gastric cancer in the upper third of the stomach. World J Surg. 2006;30(10):1870–6.
- Salvon-Harman JC, Cady B, Nikulasson S, Khettry U, Stone MD, Lavin P. Shifting Proportions of Gastric Adenocarcinomas. Arch Surg. 1994;129(4):381–9.
- Katai H, Sano T, Fukagawa T, Shinohara H, Sasako M. Prospective study of proximal gastrectomy for early gastric cancer in the upper third of the stomach. Br J Surg. 2003;90(7):850–3.
- Korean Gastric Cancer Association Nationwide Survey on Gastric Cancer in 2014. J Gastric Cancer. 2016;16(3):131–40.
- An JY, Youn HG, Choi MG, Noh JH, Sohn TS, Kim S. The difficult choice between total and proximal gastrectomy in proximal early gastric cancer. Am J Surg. 2008;196(4):587–91.
- Harrison LE, Karpeh MS, Brennan MF. Total gastrectomy is not necessary for proximal gastric cancer. Surgery. 1998;123(2):127–30.
- Hayami M, Hiki N, Nunobe S, Mine S, Ohashi M, Kumagai K, et al. Clinical outcomes and evaluation of laparoscopic proximal gastrectomy with double-flap technique for early gastric cancer in the upper third of the stomach. Ann Surg Oncol. 2017;24(6):1635–42.
- Jung DH, Lee Y, Kim DW, Park YS, Ahn SH, Park DJ, et al. Laparoscopic proximal gastrectomy with double tract reconstruction is superior to laparoscopic total gastrectomy for proximal early gastric cancer. Surg Endosc. 2017;31(10):3961–9.
- Nomura E, Lee SW, Kawai M, Yamazaki M, Nabeshima K, Nakamura K, et al. Functional outcomes by reconstruction technique following laparoscopic proximal gastrectomy for gastric cancer: Double tract versus jejunal interposition. World J Surg Oncol. 2014. https://doi.org/10.1186/ 1477-7819-12-20.
- Ahn SH, Jung DH, Son SY, Lee CM, Park DJ, Kim HH. Laparoscopic doubletract proximal gastrectomy for proximal early gastric cancer. Gastric Cancer. 2014;17(3):562–70.
- Buhl K, Schlag P, Herfarth C. Quality of life and functional results following different types of resection for gastic carcinoma. Eur J Surg Oncol. 1990;16(4):404–9.
- Karanicolas PJ, Graham D, Gönen M, Strong VE, Brennan MF, Coit DG. Quality of life after gastrectomy for adenocarcinoma: a prospective cohort study. Ann Surg. 2013;257(6):1039–46.
- Nakamura M, Nakamori M, Ojima T, Katsuda M, Iida T, Hayata K, et al. Reconstruction after proximal gastrectomy for early gastric cancer in the upper third of the stomach: an analysis of our 13-year experience. Surgery. 2014;156(1):57–63.
- 24. Takeshita K, Saito N, Saeki I, Honda T, Tani M, Kando F, et al. Proximal gastrectomy and jejunal pouch interposition for the treatment of early cancer in the upper third of the stomach: Surgical techniques and evaluation of postoperative function. Surgery. 1997;121(3):278–86.
- Tokunaga M, Ohyama S, Hiki N, Hoshino E, Nunobe S, Fukunaga T, et al. Endoscopic evaluation of reflux esophagitis after proximal gastrectomy: Comparison between esophagogastric anastomosis and jejunal interposition. World J Surg. 2008;32(7):1473–7.
- Nozaki I, Hato S, Kobatake T, Ohta K, Kubo Y, Kurita A. Long-term outcome after proximal gastrectomy with jejunal interposition for gastric cancer compared with total gastrectomy. World J Surg. 2013;37(3):558–64.
- Chang HY, Byung HS, Won KH, Won KP. Proximal gastrectomy reconstructed by jejunal pouch interposition for upper third gastric cancer: prospective randomized study. World J Surg. 2005;29(12):1592–9.
- Iwata T, Kurita N, Ikemoto T, Nishioka M, Andoh T, Shimada M. Evaluation of reconstruction after proximal gastrectomy: prospective comparative study of jejunal interposition and jejunal pouch interposition. Hepatogastroenterology. 2006;53(68):301–3.

- 29. Shiraishi N, Adachi Y, Kitano S, Kakisako K, Inomata M, Yasuda K. Clinical outcome of proximal versus total gastrectomy for proximal gastric cancer. World J Surg. 2002;26(9):1150–4.
- Sakuramoto S, Yamashita K, Kikuchi S, Futawatari N, Katada N, Moriya H, et al. Clinical experience of laparoscopy-assisted proximal gastrectomy with toupet-like partial fundoplication in early gastric cancer for preventing reflux esophagitis. J Am Coll Surg. 2009;209(3):344–51.
- Aikou T, Natsugoe S, Shimazu H, Nishi M. Antrum preserving double tract method for reconstruction following proximal gastrectomy. Jpn J Surg. 1988;18(1):114–5.
- Kamikawa YKT, Kamiyama S, et al. A new procedure of esophagogastrostomy to prevent reflux following proximal gastrectomy (in Japanese). Shoukakigeka. 2001;24:1053–60.
- Mine S, Nunobe S, Watanabe M. A novel technique of anti-reflux esophagogastrostomy following left thoracoabdominal esophagectomy for carcinoma of the esophagogastric junction. World J Surg. 2015;39(9):2359–61.
- Shoji Y, Nunobe S, Ida S, Kumagai K, Ohashi M, Sano T, et al. Surgical outcomes and risk assessment for anastomotic complications after laparoscopic proximal gastrectomy with double-flap technique for upper-third gastric cancer. Gastric Cancer. 2019. https://doi.org/10.1007/ s10120-019-00940-0.
- Japanese Gastric Cancer Association. Japanese gastric cancer treatment guidelines 2018 (5th edition). Gastric Cancer. 2020. https://doi.org/10. 1007/s10120-020-01042-y.
- Kubo H, Komatsu S, Ichikawa D, Kawaguchi T, Kosuga T, Okamoto K, et al. Impact of body weight loss on recurrence after curative gastrectomy for gastric cancer. Anticancer Res. 2016;36(2):807–13.
- Jung YJ, Kim DJ, Lee JH, Kim W. Safety of intracorporeal circular stapling esophagojejunostomy using trans-orally inserted anvil (OrVil[™]) following laparoscopic total or proximal gastrectomy—comparison with extracorporeal anastomosis. World J Surg Oncol. 2013. https://doi.org/10.1186/ 1477-7819-11-209.
- Hirahara N, Monma H, Shimojo Y, Matsubara T, Hyakudomi R, Yano S, et al. Reconstruction of the esophagojejunostomy by double stapling method using EEATM OrVilTM in laparoscopic total gastrectomy and proximal gastrectomy. World J Surg Oncol. 2011. https://doi.org/10.1186/ 1477-7819-9-55.
- Hiki N, Fukunaga T, Yamaguchi T, Nunobe S, Tokunaga M, Ohyama S, et al. Laparoscopic esophagogastric circular stapled anastomosis: a modified technique to protect the esophagus. Gastric Cancer. 2007;10(3):181–6.
- 40. Wong J, Cheung H, Lui R, Fan YW, Smith A, Siu KF. Esophagogastric anastomosis performed with a stapler: the occurrence of leakage and stricture. Surgery. 1987;101(4):408–15.
- Tokunaga Y, Ryo J, Kitaoka A, Yagi T, Tokuka A, Ohsumi K. Jejunal pouch to avoid stricture after esophagojejunostomy with circular stapler. J Am Coll Surg. 1999;189(5):466–9.
- Takeyoshi I, Ohwada S, Ogawa T, Kawashima Y, Ohya T, Kawate S, et al. Esophageal anastomosis following gastrectomy for gastric cancer: comparison of hand-sewn and stapling technique. Hepatogastroenterology. 2000;47(34):1026–9.
- Kuroda S, Nishizaki M, Kikuchi S, Noma K, Tanabe S, Kagawa S, et al. Double-flap technique as an antireflux procedure in esophagogastrostomy after proximal gastrectomy. J Am Coll Surg. 2016;223(2):e7–13.
- 44. Kuroda S, Choda Y, Otsuka S, Ueyama S, Tanaka N, Muraoka A, et al. Multicenter retrospective study to evaluate the efficacy and safety of the double-flap technique as antireflux esophagogastrostomy after proximal gastrectomy (rD-FLAP Study). Ann Gastroenterol Surg. 2019;3(1):96–103.
- 45. Shibasaki S, Suda K, Nakauchi M, Kikuchi K, Kadoya S, Ishida Y, et al. Robotic valvuloplastic esophagogastrostomy using double flap technique following proximal gastrectomy: technical aspects and short-term outcomes. Surg Endosc. 2017;31(10):4283–97.

Publisher's Note

Springer Nature remains neutral with regard to jurisdictional claims in published maps and institutional affiliations.