CASE REPORT

BMC Surgery

Open Access

Mini-laparoscopic cholecystectomy: evolution of a new technique



Ali Warsi¹, Andrew Natsuki Wilson¹, Kin Seng Tong¹, Jonathan Gan² and Ho Lun Chong^{1,3*}

Abstract

Background: Since the first laparoscopic cholecystectomy (LC) in 1985, there has been much advancement in laparoscopic surgery in terms of reduction in number and size of ports. We report a new technique of performing mini laparoscopic cholecystectomy using only three ports, 5 mm each. The indications of this procedure include GB polyps, GB dyskinesia, microlithiasis, and idiopathic pancreatitis.

Case presentation: In this case report, we present a new technique that has been performed safely in a 49-yearold male patient with pancreatitis caused by microlithiasis. This was performed using a novel three port procedure consisting of only 5 mm ports, and he was discharged as a day case without complications. Informed patient consent was obtained.

Conclusions: The fundamentals of this mini-LC technique remain the same as that of a standard laparoscopic cholecystectomy throughout the procedure. It is a feasible option in selected cases, and it has the potential to further augment the inherent benefits of minimal access surgery namely less analgesia, improved cosmesis and faster recovery. Further trials will help ascertain its potential advantages.

Keywords: General surgery, Gastrointestinal surgery, Pancreas and biliary tract, Cholecystectomy

Background

Since the first laparoscopic cholecystectomy (LC) performed by Muhe in 1985 [1], there are several modifications in its technique in terms of reductions in number and size of ports. The conventional or standard technique consists of four port LC—10 mm \times 2 and 5 mm \times 2 ports. There are now many modified or new techniques to this conventional four-port technique, such as threeport or single incision surgery [1, 2]. Port sizes have also reduced from the standard 10 mm trocar to 5 mm, 3 mm or 2 mm [3]. Due to the numerous possible combinations of reduced port size and/or number in laparoscopic cholecystectomy, different names have been given to these modifications, such as 'mini-laparoscopic cholecystectomy', 'micro-laparoscopic cholecystectomy' and

*Correspondence: h.l.chong@lancaster.ac.uk ³ 23 Nightingale House, Pointer Court, Lancaster LA1 4JT, UK

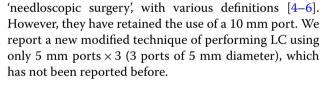

Case presentation

A 49-year-old man was admitted with epigastric pain. History suggestive of acute pancreatitis was confirmed on routine investigations with a raised amylase of 1040. Investigations to elicit the common aetiology of acute pancreatitis were normal: absence of gallstones (GS) on ultrasound (USS), lack of history of alcohol intake, normal lipids and calcium. He was not on any regular medications. He was readmitted again over the course of the next 3 months with similar presentation and raised amylase but normal USS and again normal liver function tests. His gastroscopy and repeat USS of the abdomen were normal. A subsequent endoscopic ultrasound



© The Author(s) 2021. **Open Access** This article is licensed under a Creative Commons Attribution 4.0 International License, which permits use, sharing, adaptation, distribution and reproduction in any medium or format, as long as you give appropriate credit to the original author(s) and the source, provide a link to the Creative Commons licence, and indicate if changes were made. The images or other third party material in this article are included in the article's Creative Commons licence, unless indicated otherwise in a credit line to the material. If material is not included in the article's Creative Commons licence and your intended use is not permitted by statutory regulation or exceeds the permitted use, you will need to obtain permission directly from the copyright holder. To view a copy of this licence, visit http://creativecommons.org/licenses/by/4.0/. The Creative Commons Public Domain Dedication waiver (http://creativecommons.org/publicdomain/zero/1.0/) applies to the data made available in this article, unless otherwise stated in a credit line to the data.

Full list of author information is available at the end of the article

revealed microlithiasis, a recognised cause for pancreatitis [7]. The gall bladder status was Parkland grading scale Grade 1 [8]. He was subsequently listed for LC. This was performed using a novel three port procedure consisting of only 5 mm ports, and he was discharged as a day case without complications. Informed patient consent was obtained.

The surgical technique is fundamentally similar to a standard LC and is demonstrated in Figs. 1, 2, 3 and 4. Standard disposable 5 mm balloon ports \times 3 (applied sciences) were placed in supraumbilical, epigastric and RUQ

(in midclavicular line). The standard 4th port in the anterior axillary line was not inserted in this case. We used a high quality 5 mm camera in the umbilical port. The other two ports each 5 mm were inserted under direct vision. Patient was in reverse Trendelenburg position with right side of the patient tilted to the left by approximately 30°. A Maryland forceps and diathermy hook was used via the epigastric port and a Johans forceps via the RUQ port. The gallbladder (GB) was grasped at a convenient point just above the Hartmann's pouch and retracted upwards and outwards or downwards as required to gain

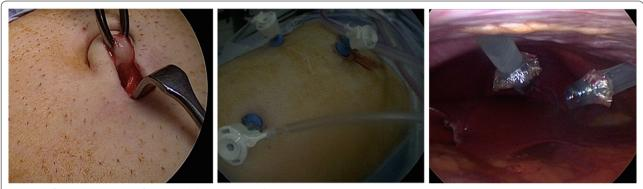

Fig. 1 (Left to right) Creation of 5 mm umbilical port, Port placement during surgery, Laparoscopic view during surgery

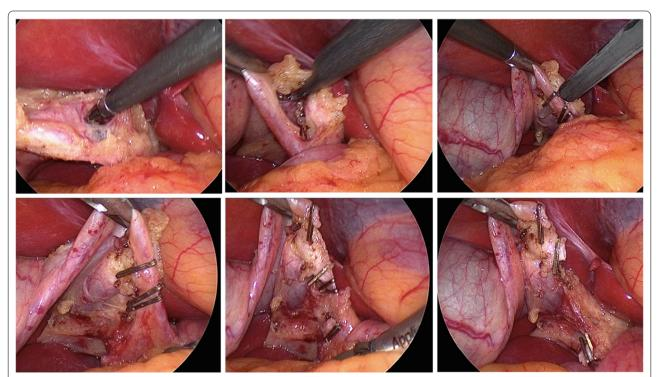

Fig. 2 (Upper row left to right) Demonstration and dissection of Calot's triangle, clipping of cystic duct of GB. (Bottom row left to right) Demonstration of critical view, clipping and cutting of cystic duct and cystic artery

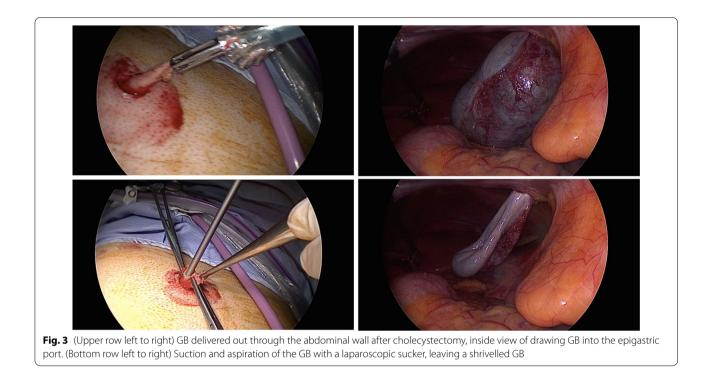

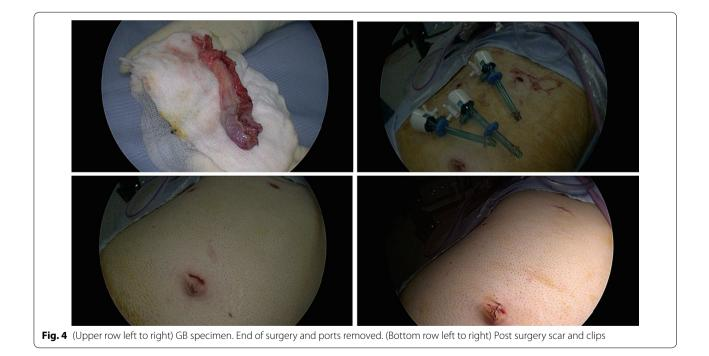

exposure to the Calot's triangle. A Maryland forceps and hook connected to diathermy was used to grasp and strip or divide the peritoneum and create windows on the lateral side and medial sides of the Calot's triangle staying close to the GB. Sufficient length of cystic duct and artery were displayed, clipped with a 5 mm laparoscopic clipper-2 proximally and 1 distally and divided. The GB was dissected off the liver bed. Through the 5 mm epigastric port the GB was grasped with a Johans forceps near its cystic duct end and withdrawn into the port. The port was gently withdrawn such that the distal GB and the distended fundus was snugly stuck into the epigastric port and the proximal end protruding from the abdominal wall. A small incision between two clips to this exposed part of the GB allowed suction and aspiration of the GB with a laparoscopic sucker to leave a shrivelled G.B. This was easily coaxed out, withdrawn and sent for histology. The epigastric port was reinserted to carry out a final inspection of the operative field and help with infiltration of Marcaine-20 mls of 0.25% marcaine to the GB fossa and 20 mls of 0.5% to the three ports. Ports were removed under direct vision checking that there was no bleeding or oozing. 'J' Needle Vicryl '1' suture was used to close the 5 mm umbilical port and skin was closed with single staple to be removed in 8 days and Mepore dressing applied. This patient was discharged with uneventful postoperative recovery as a day case.

Discussion and conclusion

We present the first reported case of a three port 5 mm only mini LC. This technique has evolved and has been standardised over the course of last 5-10 years. The author has experience of assisting and performing three port LC previously. However, this included two ports of 10 mm and 1 of 5 mm, and this technique has previously been reported [9]. With the availability of 5 mm good quality camera and a 5 mm laparoscopic clip applier the author was able to perform three port LC with a 10 mm \times 1 and 5 mm ports \times 2. The author then realised that for selected cases, a 10 mm port may not be necessary to extract the gall bladder. Hence 5 mm \times 4 port LC was performed in 2015 which at the time was not previously reported. It was then felt that the need for the 4th port or the lateral most port in the anterior axillary line might not be necessary. On 16th July 2016, the novel mini LC needing only 3, 5 mm laparoscopic ports was performed. Subsequently we have performed 10 cases with 3 or 4 port 5 mm LC with good outcomes. The indications to perform this procedure in selected cases are GB polyps, GB dyskinesia, microlithiasis, and cases of pancreatitis where no cause has been identified. The gall bladder status of these cases range from Parkland grading scale Grades 1–2 [8]. Regarding cases involving large gallstones, enlargement of the retrieval port may still be required.

The basic fundamentals of the laparoscopic cholecystectomy procedure as per the Tokyo guidelines in 2018 remain unchanged [10]. The GB is appropriately retracted to develop a plane in the Calot's triangle area and allow for its boundaries to be identified. Dissection is then started from the posterior leaf of the peritoneum covering the neck of the GB to expose the GB surface above Rouviere's sulcus. The plane of dissection of the GB surface is maintained throughout the procedure. Dissection of the lower part of the GB bed (at least one third) is performed to obtain a 'critical view of safety' of the Calot's triangle. This critical view is maintained before clipping and dividing both the cystic duct and cystic artery. Given that these principles stay the same in this procedure and there is no change in fundamental methods technique associated with LC, this procedure does not need to be notified to the medical governance committee as advised by the National Institute of Clinical Excellence (NICE) new interventional procedures guide-lines (2009) [11].

The various nomenclature and approaches to mini LC has been very well summarised in the review article by Haribhakti et al. [12]. Performing laparoscopic cholecystectomy with reduced port number and/or size brings its own technical challenges; for instance, the vision achieved with a 5 m camera is limited compared to that with a 10 mm one. Nonetheless, a good view of Calot's triangle is still possible in patients with a short GB and a floppy liver [12]. Since the 5 mm camera image quality is not as good as that of a 10 mm, it is of utmost importance that a good quality 5 mm camera be used so as not to compromise the dissection and division of cystic duct and artery and avoid damage to other structures namely the common bile duct (CBD). Moreover, it is possible to facilitate visualisation of the Calot's triangle by fundal traction, achieved via a suture inserted from the right lower chest wall [12]. In our experience, we had been able to perform mini-laparoscopic cholecystectomies successfully without requiring fundal traction in selected patients for the indications discussed earlier. Besides, using our gallbladder retrieval technique, we did not need to dilate or increase the size of the incision in any of our mini LC cases, hence preserving the 5 mm scars post operatively.

Mini-laparoscopic cholecystectomy offers numerous potential advantages. In terms of reduced port number, Trichak randomised 200 consecutive patients undergoing elective laparoscopic cholecystectomy to be treated either with a three- or four-port technique, and demonstrated that the former resulted in less pain, lower cost and fewer scars [9]. Al-Azawi et al. undertook a retrospective review of 495 patients receiving either threeport or four-port laparoscopic cholecystectomies and found that the three-port procedure was associated with less pain and a shorter hospital stay [13]. Mayir et al. showed that the three-port approach was comparable to the four-port approach in terms of operation time, length of stay in hospital, complication rate, and rate of conversion to open surgery [14]. With regards to reduced port size, Novitsky et al. reported decreased early postoperative incisional pain and superior cosmetic results in 79 elective laparoscopic cholecystectomies performed using 10 mm umbilical, 5 mm epigastric, 2 mm subcostal

and 2 mm lateral ports [5]. Furthermore, a retrospective review by McCormack et al. of 79 patients who had undergone elective laparoscopic cholecystectomies via a 5 mm trocar for the umbilical port and 3 mm trocars for other ports demonstrated good results with no conversion to open surgery nor intra- or post-operative complications [6]. It is notable that in their study, an endocatch bag was used to deliver the GB out through the 5 mm port, which is different from the technique described in our paper. Shaikh et al. compared the use of the standard four trocars (10 mm \times 2, 5 mm \times 2) with mini-laparoscopic cholecystectomy using three 3 mm ports and one 10 mm port, and found that the latter was not only comparable to the standard ports in terms of blood loss, post-operative pain, analgesia requirement and mobilisation, but was also associated with earlier return to work and superior cosmetic outcomes [15].

In conclusion, our novel mini LC involving only three 5 mm ports is an feasible option in selected cases, converting to the four-port in difficult cases if required so as not to compromise safety. It has the potential to augment the inherent benefits of minimal access surgery. Further trials will help ascertain its potential advantages.

Abbreviations

LC: Laparoscopic cholecystectomy; GB: Gallbladder; CBD: Common bile duct; GS: Gallstones; USS: Ultrasound; NICE: National Institute of Clinical Excellence.

Acknowledgements

Not applicable.

Authors' contributions

AW: Conception and design, critical revision of the article, and final approval of the manuscript. ANW, HLC: Acquisition of data, critical revision, and final approval of the manuscript. KST, JG: Conception and design, drafting the article, and final approval of the manuscript. All authors read and approved the final manuscript.

Funding

Not applicable.

Availability of data and materials

The data that support the findings of this study are available from the corresponding author, upon reasonable request.

Declarations

Ethics approval and consent to participate

This research does not require Ethics Committee approval. All the procedures have been performed in accordance with the Helsinki Declaration of 1964 and later versions.

Consent for publication

Written informed consent was obtained from the patient in regard to the publication of this paper and the associated images.

Competing interests

The authors declare that they have no competing interests to disclose.

Author details

¹General Surgery, University Hospitals of Morecambe Bay NHS Foundation, Lancaster, UK. ²Department of Surgery and Cancer, Imperial College London, London, UK. ³23 Nightingale House, Pointer Court, Lancaster LA1 4JT, UK.

Received: 17 May 2021 Accepted: 27 October 2021 Published online: 03 November 2021

References

- Endo S, Souda S, Nezu R, Yoshikawa Y, Hashimoto J, Mori T, Uchikoshi F. A new method of laparoscopic cholecystectomy using three trocars combined with suture retraction of gallbladder. J Laparoendosc Adv Surg Tech. 2001;11(2):85–8.
- Hong TH, You YK, Lee KH. Transumbilical single-port laparoscopic cholecystectomy. Surg Endosc. 2009;23(6):1393.
- Yuan RH, Lee WJ, Yu SC. Mini-laparoscopic cholecystectomy: a cosmetically better, almost scarless procedure. J Laparoendosc Adv Surg Tech. 1997;7(4):205–11.
- Piskun G, Rajpal S. Transumbilical laparoscopic cholecystectomy utilizes no incisions outside the umbilicus. J Laparoendosc Adv Surg Tech A. 1999;9:361–4.
- Novitsky YW, Kercher KW, Czerniach DR, Kaban GK, Khera S, Gallagher-Dorval KA, et al. Advantages of mini-laparoscopic vs conventional laparoscopic cholecystectomy: results of a prospective randomized trial. Arch Surg. 2005;140:1178–83.
- McCormack D, Saldinger P, Cocieru A, House S, Zuccala K. Microlaparoscopic cholecystectomy: an alternative to single-port surgery. J Gastrointest Surg. 2011;15:758–61.
- Saraswat VA, Sharma BC, Agarwal DK, Kumar R, Negi TS, Tandon RK. Biliary microlithiasis in patients with idiopathic acute pancreatitis and unexplained biliary pain: response to therapy. J Gastroenterol Hepatol. 2004;19(10):1206–11.
- Madni TD, Leshikar DE, Minshall CT, Nakonezny PA, Cornelius CC, Imran JB, Clark AT, Williams BH, Eastman AL, Minei JP, Phelan HA, Cripps MW. The Parkland grading scale for cholecystitis. Am J Surg. 2018;215(4):625–30.
- Trichak S. Three-port vs standard four-port laparoscopic cholecystectomy. Surg Endosc. 2003;17(9):1434–6.
- Wakabayashi G, Iwashita Y, Hibi T, Takada T, Strasberg SM, Asbun HJ, Endo I, Umezawa A, Asai K, Suzuki K, Mori Y. Tokyo Guidelines 2018: surgical management of acute cholecystitis: safe steps in laparoscopic cholecystectomy for acute cholecystitis (with videos). J Hepatobiliary Pancreat Sci. 2018;25(1):73–86.
- https://www.nice.org.uk/media/default/about/what-we-do/nice-guida nce/niceinterventional-procedures/interventional-procedures-progr amme-process-guide.pdf.
- 12. Haribhakti SP, Mistry JH. Techniques of laparoscopic cholecystectomy: nomenclature and selection. J Minim Access Surg. 2015;11(2):113–8.
- Al-Azawi D, Houssein N, Rayis AB, McMahon D, Hehir DJ. Three-port versus four-port laparoscopic cholecystectomy in acute and chronic cholecystitis. BMC Surg. 2007;7:8.
- Mayir B, Dogan U, Koc U, Aslaner A, Bilecik T, Ensari CO, et al. Safety and effectiveness of three-port laparoscopic cholecystectomy. Int J Clin Exp Med. 2014;7(8):2339–42.
- Shaikh HR, Abbas A, Aleem S, Lakhani MR. Is mini-laparoscopic cholecystectomy any better than the gold standard?: a comparative study. J Min Access Surg. 2017;13:42–6.

Publisher's Note

Springer Nature remains neutral with regard to jurisdictional claims in published maps and institutional affiliations.