# RESEARCH

# **Open Access**



# Stable osteosynthesis of cage in cage technique for surgical treatment of proximal humeral fractures

Jiantao Li<sup>1,2†</sup>, Yuan Gao<sup>3†</sup>, Caixia Yin<sup>4†</sup>, Hao Zhang<sup>1,2</sup>, Shaobo Nie<sup>1,2</sup>, Hui Guo<sup>1,2</sup>, Chenliang Quan<sup>1,2</sup>, Hua Chen<sup>1,2\*</sup> and Wei Zhang<sup>1,2\*</sup>

# Abstract

**Background:** The treatment of a displaced proximal humeral fracture is still a matter of controversy. The purpose of this study was to report outcomes at a long-term follow-up after fixation augmentation using peek (polyether-ether-ketone) cage and locking compression plate (LCP).

**Methods:** A total of 27 patients (average age 53.8 years, range 19–86 years) were treated with peek cage and LCP. All of them had a minimum radiographic and clinical follow-up of 1 years. Outcomes were assessed using the Constant-Murley score (CMS), disability of the arm, shoulder and hand (DASH) score. Complications were also recorded during follow-up.

**Results:** The average follow-up was 28 months (range 12–48 months). The mean functional outcomes were as follows: CMS, 73.3 (range 61–86); DASH, 45.9 (range 27–68). A total of 4 patients had complications: osteonecrosis developed in one patient, loss of reduction was observed in 1 patient and stiffness was occurred in two patients.

**Conclusion:** The use of peek cage and LCP has been a valuable option in the treatment of proximal humeral fractures. The complication rate was acceptable. Suitable void filler in the proximal humerus for reconstructing the medial column integrity attains mechanical stability in reducing the incidence of the complications.

Keywords: Locking compression plate, Peek cage, Proximal humeral fractures, Medial support

# Background

Proximal humeral fractures account for 5–6% of all adult fractures [1], and the majority occur in elderly individuals [2]. Displaced proximal humeral fractures require surgical treatment in order to achieve fracture stability and allow for early motion. But surgical management still remains difficult because intraoperative reduction and fixation stability sometimes are unpredictable.

<sup>†</sup>Jiantao Li, Yuan Gao and Caixia Yin contributed equally to this work <sup>1</sup> Department of Orthopaedics, Chinese PLA General Hospital, No. 28

Fuxing Road, Beijing 100853, China

Full list of author information is available at the end of the article



Although biomechanical data and clinical outcomes of LCP have shown promise in treating displaced fractures in general, complication rates of 49% have been reported, and varus malunion and screw perforation are the most two common complications [3, 4]. Hardeman et al. [5] noted worst results in the significantly displaced varus articular fracture in the older patient. Recent studies have demonstrated the importance of reduction and mechanical support of medial column in fracture fixation. Gardner et al. [6] has shown that fractures without medial buttress obtained, even though with anatomic reduction and with screws inferomedial-humeral-head fixation, suffered 29% rate of reduction loss and screw penetration. Accordingly, an intramedullary fibular allograft has been

© The Author(s) 2021. **Open Access** This article is licensed under a Creative Commons Attribution 4.0 International License, which permits use, sharing, adaptation, distribution and reproduction in any medium or format, as long as you give appropriate credit to the original author(s) and the source, provide a link to the Creative Commons licence, and indicate if changes were made. The images or other third party material in this article are included in the article's Creative Commons licence, unless indicated otherwise in a credit line to the material. If material is not included in the article's Creative Commons licence and your intended use is not permitted by statutory regulation or exceeds the permitted use, you will need to obtain permission directly from the copyright holder. To view a copy of this licence, visit http://creativecommons.org/licenses/by/4.0/. The Creative Commons Public Domain Dedication waiver (http://creativecommons.org/publicdomain/zero/1.0/) applies to the data made available in this article, unless otherwise stated in a credit line to the data.

<sup>\*</sup>Correspondence: chenhua0270@126.com; bszw@hotmail.cim

used as an adjunct to the locking plate to provide supplementary medial support in proximal humeral fractures with medial cortex comminution [7, 8]. However, complications of humeral head varus occurred in some related reports [9].

In this study, we present a novel technique and clinical experience using a peek cage to fill the cavity under the humeral head and to provide a medial structural buttress in the treatment of displaced proximal humeral fractures. Peek cage locates in a "cage space" formed by locking screws of LCP (Fig. 1). The purpose of this study is to report outcomes during a period between 1 and 4 years follow-up after surgical treatment with emphasis on the complication rate and function results.

# Methods

This study has been reported in line with the PROCESS criteria [10].

During the period of June 2016 and June 2019, patients with displaced proximal humeral fractures were treated by LCP with peek cage at our hospital. In all of the cases,

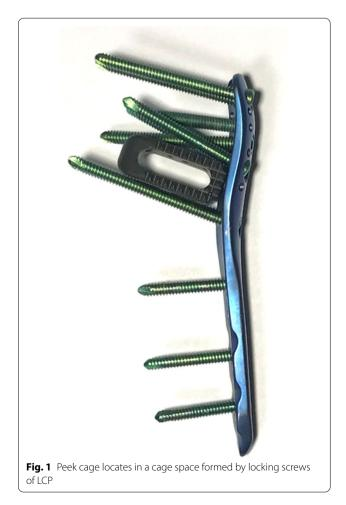

standard anteroposterior radiograph and computed tomography (CT) scan were performed before surgery. The fractures were classified using the Neer classification.

The proposed operation was offered to medically fit patients with 2–4-part displaced proximal humeral fracture with or without fracture-dislocation. Medial cortex comminution, disengagement of the head from the shaft, or severe angular deformity < 90° or > 160° of the humeral head with respect to the shaft were used as indications for surgery.

We excluded patients with an isolated tuberosity fracture, a pathological fracture, bilateral fracture, previous shoulder injury, multiple injuries, or serious nervous or vascular injury, as well as those presenting beyond 4 weeks after injury.

This research was approved by the Institutional Ethical Committees of the hospital. Each patient signed the informed consent to publish the information/image(s) in an online open-access publication.

# **Operative protocol**

All patients are placed in a beach chair position on a radiolucent operating table. A standard deltopectoral approach is performed. With the axillary nerve identified and protected, the lateral fracture lines are exposed. Nonabsorbable sutures are placed in the supraspinatus, infraspinatus, and subscapularis tendons to allow for traction and reduction of the tuberosity and humeral head fragments. Then, a laminar spreader is put into the intramedullary canal through a lateral cortical window of tuberosity fracture to help keep alignment of the humeral head and shaft. The main goal of the initial operation is to focus on the reduction of the medial cortical column of the proximal humerus. K-wires could be used to provisionally stabilize the reduction. An approximately 2-4 cm length of the peek cage (Concorde, Synthes, Switzerland) is inserted through the lateral fracture window into the medial site of the humeral head fragment as both an indirect reduction tool and mechanical support for the prevention of varus displacement and deformity of the humeral head. Fractures with high-energy mechanisms and medial comminution, or those with osteoporotic bone and persistent medial malalignment following reduction maneuvers, may both be indications for cage augmentation. The cage is inserted to a depth such that the approximate midpoint of the cage is to support effect for humeral head, greater tuberosity, and medial cortical bone. In order to foster osteointegration, bovine cancellous xenogenous bone granules are packed into the cavity and around the peek cage. After that, the rotator cuff sutures are passed through the holes in the head of LCP (Synthes, Switzerland). The LCP is placed between 5 and 10 mm lateral to the bicipital groove and

15–20 mm inferior to the vertex of the humerus head. At this point, anteroposterior (AP) and lateral fluoroscopic views are obtained to ensure that the cage and plate are in the proper position. Head-locking screws are placed in the subcortical bone and distal screws are placed in the shaft. Proximal screws also work to hinge the cage of the humeral surgical neck, maintain the cage into the inferior humeral head, potentially completing the medial reduction and providing medial buttress (Fig. 2). The rotator cuff sutures that were previously placed through the suture holes in the plate are tied to complete the fixation. After careful irrigation, a negative suction drain is placed in the wound followed by layer closure.

In 3-part fractures, we use the same technique with the sutures through the tendons, aiding manipulation, reduction, and temporary fixation fractures. The space under the head is filled with peek cage and bovine cancellous xenogenous bone granules allocated with an inferior vertex in the shaft and the larger base along the internal surface of the calcar. Subsequently, sutures placed through the insertions of each rotator cuff tendon increase stability, and should be used as well as the plate and screws.

In 4-part fractures, we insert sutures into the subscapularis tendon, the supraspinatus tendon, and infraspinatus tendon to provide anchors for reduction, and temporary fixation of the greater and lesser tuberosities. A laminar spreader is put into the intramedullary canal through a lateral cortical window of tuberosity fracture to help keep alignment of the humeral head and shaft. Once the proper correspondence between the head and diaphyseal fracture lines was identified, the peek cage and bovine cancellous xenogenous bone granules are inserted through the lateral fracture window into the medial site of the humeral head fragment. Then attach and fix the plate to the proximal humerus. Sufficient calcar support (screws) is necessary to resist recurrent varus deformity.

#### Postoperative care

Postoperatively, patients were immobilized in a sling, and immediate passive mobilization and pendulum exercises were encouraged 1 time per day. In addition, supervised physiotherapy was carried out and gradually ceased around 3 weeks, including a standard protocol of nonweightbearing exercise, active-assisted range of motion, and gentle passive range of motion. The forward elevation and abduction were limited to 100°, and external rotation was limited to 30°.

# Outcome assessment

Patients were clinically followed up which included examination of routine radiographs (AP view and "Y" view) to evaluate the quality of reconstruction, healing, and possible necrosis.

The "humeral head height" between the superior edge of the humeral head and the top edge of the proximal plate was measured on AP radiographs of the shoulder, postoperatively, and at last follow-up. A decrease of the height > 5 mm was interpreted as a loss of reduction. The humeral neck-shaft angle was measured as Agudelo's description [11].

Patients were assessed using the Constant-Murley score (CMS), disability of the arm, shoulder and hand (DASH)

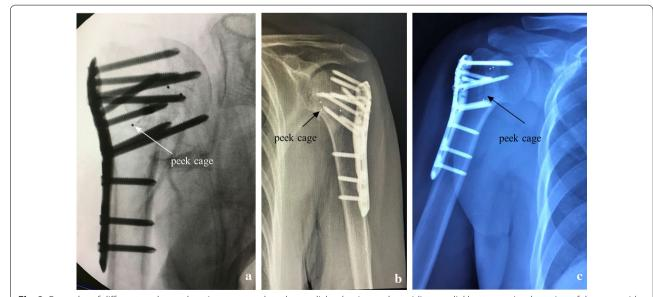

Fig. 2 Examples of different peek cage locations to complete the medial reduction and providing medial buttress. a Implantation of the cage with a tilt angle to the humeral head. b Peek cage with a more horizontal and lower position. c Peek cage with vertical position to the proximal fragment

score. Complications, such as loss of reduction, varus malunion, screw perforation, infection, and humeral head necrosis, were recorded during the follow-up.

# Statistical analysis

A descriptive analysis of the data was performed by SPSS 22.0 software, with average values and the associated 95% confidence intervals (CIs) and ranges reported. Complication and functional data were stratified by age groups: young adult (18–44 years old); adult (45–59 years old); elderly ( $\geq$  60 years old). We used the Chi-square and Fisher's exact tests to analyze the categorical variables between age groups in terms of complication data. The Kruskal–Wallis test was used to compare the groups of functional data. P<0.05 was considered statistically significant.

# Results

Twenty seven patients were included, in which all patients had an early follow-up of 6 weeks and a minimum follow-up of 12 months [average follow-up, 28 months (95% CI 23–33 months); range 12–48 months]. There were 14 males and 13 females. 21 (77.8%) cases were with the dominant arm. 18 patients suffered from medial comminution. The mean angle of the postoperative humeral neck-shaft was 128.71 degrees. According to the postoperative humeral neck-shaft angle, there were 23 patients with anatomical reduction, 3 patients with acceptable reduction and 1 patient with malreduciton. More details were listed in Table 1 and shown in Figs. 3, 4.

Mean active anterior elevation was 150°. Of all patients, 11 (40.7%) cases achieved internal rotation to T7; 9 (33.3%) cases to T12; 3 (11.1%) cases to L4; and 4 (14.8%) cases to the buttock. All the patients got fracture healing, the mean CMS and DASH scores were 73.3 (range 61–86) and 45.9 (range 27–68), respectively. More details were listed in Table 2.

A total of four patients (14.8% of 27) experienced complications. Osteonecrosis was diagnosed in one patient with 24 months follow-up, but the patient was satisfied with the overall outcomes and without any revision surgery. Loss of reduction was observed in one patient and without any further treatment. Stiffness was observed in two patients, one of whom declined additional treatment and the other one underwent arthroscopic release for stiffness. More details were listed in Tables 3, 4.

# Discussion

This is a retrospective study of peek cage and LCP used in the treatment of displaced proximal humeral fractures. Healing was achieved in all patients with a better functional outcome and a lower complication rate. Therefore, fixation augmentation using peek cage played an

aphic Data				
	Total Group (no. [%])	Mean Age (Range)(yr)		
	27	53.8 (19–86)		

	[%])	
All patients	27	53.8 (19–86)
Male	14 (51.9)	55.6 (19–83)
Female	13 (48.1)	51.9 (21–86)
Injury mechanism		
Fall	18 (66.7)	51.8 (19–86)
Vehicle accident	9 (33.3)	57.9 (25–83)
Occupation		
Sedentary work	6 (22.2)	38.2 (24–68)
Manual work	5 (18.5)	42.2 (34–65)
Not working/retired	16 (59.3)	63.3 (19–86)
Neer fracture classification		
2-part	11 (40.7)	56.0 (19–83)
3-part	9 (33.3)	58.8 (24–86)
4-part	7 (25.9)	44.0 (21–76)
Head-shaft disengagement		
Residual head-shaft continuity	13 (48.1)	60.8 (19–86)
Head completely disengaged from shaft (100% translation)	14 (51.9)	47.4 (21–78)
Angulatory deformity of humeral	head	
Varus displaced fracture	12 (44.4)	60.5 (24–86)
Valgus displaced fracture	5 (18.5)	43.0 (19–75)
None or fracture-dislocation	10 (37.0)	51.2 (24–78)

important role in the treatment of displaced proximal humeral fractures. In our clinical experience, there are three major effects of peek cage as follows, (1) peek cage as volumetric filling in the medial site could prevent the humeral head collapse; (2) peek cage as a wedge construct located in the space of calcar screws or medial part of the humeral head, which provides multi-dimensional stability over LCP; (3) peek cage would not disturb the blood supply of the humeral head and provide mechanical stability that allows osteogenic tissue across the fracture site and accelerate the fracture healing.

LCP is reported as a promising treatment for proximal humeral fractures. There are several advantages of the LCP system, such as the divergent angulated configuration of locking screws, anatomic design and high rotational and angular stability [12]. However, a high complication has been reported by using LCP alone [13]. A previous study showed the use of LCP in proximal humeral fractures associated with an unexpectedly high rate of complications (36%), including screw cutout (23%), varus displacement (25%), and osteonecrosis (4%) [3]. Meier et al. reported complication of protrusion in 22% (8/36) of proximal humeral fractures using angled blade-plate [14]. Fankhauser et al. reported treating 29 proximal humeral fractures with a locking

#### Table 1 Patient Demographic Data

Variables

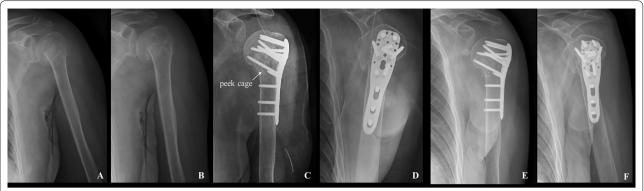

Fig. 3 Radiograph of a 47-year-old woman with 3-part fractures. a, b Preoperative X-ray film; b, c Peek cage was used as volumetric filling in the medial site to prevent the humeral head collapse, facilitating reduction, and to provide mechanical support; e, f X-ray film 3 months after the operation



Functional parameters	Young adult, Median (range)	Adult, Median (range)	Elderly, Median (range)	P value
CMS	75 (62, 86)	65 (61, 69)	76 (61, 86)	0.306
DASH	43 (30, 68)	49.5 (37, 62)	44.5 (27, 63)	0.930

# Table 2 Comparison of functional data in different age groups

## Table 3 Complications

Variable	No. (%) of Patients	Treatment	No. (%) of Patients	Final outcomes	
				CMS	DASH
Loss of reduction	1 (3.7%)	No revision	1 (3.7%)	73	59
Avascular necrosis	1 (3.7%)	No revision	1 (3.7%)	82	58
Stiffness	2 (7.4%)	No revision	1 (3.7%)	61	62
		Arthroscopic release	1 (3.7%)	75	43

**Table 4**Complications of patients in different age groups. P wasobtained from Fisher's exact test

Complications	Young adult	Adult	Elderly	P value
Yes	1 <sup>a</sup>	1 <sup>b</sup>	2 <sup>a</sup>	0.355
No	10	1	12	
Total	11	2	14	

<sup>a</sup> Stiffness, 1 case;

<sup>b</sup> Stiffness, 1 case;

<sup>c</sup> Loss of reduction, 1 case; Avascular necrosis, 1 case

proximal humeral plate [15]. They reported breakage of one plate, four episodes of redisplacement of the fracture, two cases of partial osteonecrosis, one deep infection, and two reoperations. Researchers found that lack of medial support was the main factor associated with a higher complication and a poor clinical result [6, 16, 17]. Gardner et al. [6] investigated that medial support screws played an important role in LCP fixation, but a biomechanical study showed the use of calcar screws in humeri with varus deformity without biomechanical superiority [18], and cause a high risk of humeral head necrosis [17]. Structural autograft, allograft or additional medial plate may also be used as a 'strut' to increase the medial stability in which the humeral head is displaced into varus, or if there is instability due to loss of the posteromedial calcar, but some drawbacks, such as donor-site morbidity, demanding technique and neurovascular injuries [19-22], were reported. Chen et al. [23] showed that proximal humeral fractures treated by LCP with fibular allograft had a better functional outcome and a lower complication rate compared to patients treated by LCP alone. The other two clinical studies also presented similar clinical results [24, 25]. In 2013, the results at minimal follow-up of a da Vinci device combined with minimal osteosynthesis or plates were reported in a series of 69 patients [26]. Then, Russo et al. [27] retrospectively compared the use of allograft or autograft and da Vinci device in proximal humeral fractures. They obtained excellent and good results in 83.2% of patients according to the Constant and DASH scores. In 2020, the invention team of the da Vinci device evaluated perioperative, early, and late complications in 142 patients [28]. The authors concluded that the intramedullary augmentation technique improves fracture treatment with significantly good anatomic reconstruction in complex and unstable fractures.

In the present study, a peek cage is inserted through the lateral fracture line into the proximal humerus with less invasive dissection. Osteonecrosis was diagnosed in 1 (3.7%) patient with a minimum of 24 months of followup, which is lower than the previously reported rate of 4.3% average using an external fixator [29]. We believe that the void filler can increase the mechanical stability of fractures with metaphyseal bone loss and stabilize the medial column, the head, and the tuberosity. Besides, bone graft augmentation has been considered as an effective treatment to achieve dead space-filling and a better biomechanical environment for union. Ideal bone graft substitute should be osteoinductive, osteoconductive, biocompatible, structurally similar to bone and costeffective [30]. Autologous bone graft is considered as the gold standard grafting material and is used for most comparative analysis. But the donor site infection and donor site-related pain were reported in some related studies. Xenogenic bone has been studied as an alternative to autogenous and allogenous grafts by our previous study [31]. The main component of xenogenic bovine cancellous used in the present study was the demineralized

bone matrix (DBM) with bone morphogenic protein (BMP), which showed a proper osteogenous integration of the material in animal studies [32]. DBM provides a special environment for cell migration and proliferation. The demineralization process may decrease antigenic stimulation and increase the release of BMP. BMP simulate local undifferentiated mesenchymal cells to transform into osteoblasts, and the collagenous framework of the DBM particles allows for migration of tissue into the site that may provide an additional biochemical contribution to osteogenesis.

And several technical considerations warrant emphasis. The deltopectoral approach is advised for this technique because of the direct access to the plating zone and insertion window between the fracture lines, with less invasive dissection. Close attention must be paid to the axillary nerve. Care must be taken to protect the nerve when retracting the deltoid raphe split and inserting the implants. When the peek cage is inserted, it may be not located in the proper position. With the help of fluoroscopic view, K-wire joystick or additional elevators, the peek cage can be fine-tuned. But this new technique raises several clinical considerations. Fixation augmentation by peek cage and plate may bring about excessive rigidity and stress shielding during fracture healing. And if revision surgery were required, the inner strut could be difficult to remove. Besides, the addition of peek cage for surgical treatment may be not cost-effective, which remains a major barrier to extend and promote use of it. But considering the high reoperation rates reported with current treatment, if this technique minimizes mechanical failures and revision procedures, the cost may be offset. Overall, the cage in cage technique using peek cage that locates in a cage space formed by locking screws of LCP, which forms a crucial component providing multiple-dimensional stability. Constructs by cage buttress can decrease the incidence of screw perforation, necrosis, fracture collapse, and improving shoulder function.

The main strength of this study is that all the operations were performed by the same orthopedic surgeon (WZ), which can avoid the differences caused by different surgeons' skills. However, this study is retrospective in nature and control group is lacking. The number of patients is relatively small. And all the data of patients are collected from a single center. Therefore, more multicenter prospective randomized controlled trials are needed to verify the usefulness of this new technology (Additional file 1).

# Conclusion

In conclusion, the present results showed that fixation augmentation using peek cage and LCP is a safe and effective way to allow an anatomic reduction and stable fixation and provide a sound biomechanical environment for union and maintenance of alignment in proximal humeral fractures. Suitable void filler in the proximal humerus for reconstructing the medial column integrity attains mechanical stability in reducing the incidence of the complications.

#### Abbreviations

Peek: Polyether-ether-ketone; LCP: Locking compression plate; CMS: Constant-Murley score; DASH: Disability of the arm, shoulder and hand; CT: Computed tomography; AP: Anteroposterior; DBM: Demineralized bone matrix; BMP: Bone morphogenic protein.

#### Supplementary Information

The online version contains supplementary material available at https://doi.org/10.1186/s12893-021-01235-x.

Additional file 1. The details of data in this study.

#### Acknowledgements

Not applicable.

#### Authors' contributions

JTL, YG and CXY performed most of the investigation, data analysis and wrote the manuscript; HZ, SBN, HG and CLQ contributed to interpretation of the data and analyses. HC and WZ made the conception and design. All authors have read and approved the manuscript.

#### Funding

This work was supported by The 13th Five-year Plan for Key Discipline Construction Project of PLA (A350109).

#### Availability of data and materials

All data generated or analysed during this study are included in this published article and its supplementary information files.

# Declarations

#### Ethics approval and consent to participate

The study has been approved by the Ethics Committee of Chinese PLA General Hospital under Grant No. S2020-114-01 and written informed consent was obtained from the patients for the publication of individual clinical details and accompanying images. This research has been conducted according to the ethical principles expressed in the Declaration of Helsinki.

#### **Consent for publication**

All the parents have signed the Informed Content Form. In this study, there is no any identifying personal or clinical details along with any identifying images to be published.

#### **Competing interests**

The authors declare that they have no conflicts of interest.

#### Author details

<sup>1</sup>Department of Orthopaedics, Chinese PLA General Hospital, No. 28 Fuxing Road, Beijing 100853, China. <sup>2</sup>National Clinical Research Center for Orthopedics, Sports Medicine and Rehabilitation, Beijing, China. <sup>3</sup>Department of Nursing, The First Medical Center of Chinese PLA General, Beijing, China. <sup>4</sup>Anesthesia and Operation Center, The First Medical Center of Chinese PLA General, Beijing, China.

## Received: 23 October 2020 Accepted: 26 April 2021 Published online: 04 May 2021

- Court-Brown CM, Caesar B. Epidemiology of adult fractures: a review. Injury. 2006;37(8):691–7.
- Kim SH, Szabo RM, Marder RA. Epidemiology of humerus fractures in the United States: nationwide emergency department sample, 2008. Arthritis Care Res. 2012;64(3):407–14.
- Owsley KC, Gorczyca JT. Fracture displacement and screw cutout after open reduction and locked plate fixation of proximal humeral fractures [corrected]. J Bone Joint Surg Am. 2008;90(2):233–40.
- Gorczyca JT. Fracture displacement and screw cutout after open reduction and locked plate fixation of proximal humeral fractures [corrected]. J Bone Joint Surg. 2008;90(2):233.
- Hardeman F, Bollars P, Donnelly M, Bellemans J, Nijs S. Predictive factors for functional outcome and failure in angular stable osteosynthesis of the proximal humerus. Injury. 2012;43(2):153–8.
- Gardner MJ, Weil Y, Barker JU, Kelly BT, Helfet DL, Lorich DG. The importance of medial support in locked plating of proximal humerus fractures. J Orthop Trauma. 2007;21(3):185–91.
- Tan E, Lie D, Wong M. Early outcomes of proximal humerus fracture fixation with locking plate and intramedullary fibular strut graft. Orthopedics. 2014;37(9):e822–7.
- Matassi F, Angeloni R, Carulli C, Civinini R, Di Bella L, Redl B, Innocenti M. Locking plate and fibular allograft augmentation in unstable fractures of proximal humerus. Injury. 2012;43(11):1939–42.
- He Y, He J, Wang F, Zhou D, Wang Y, Wang B, Xu S. Application of additional medial plate in treatment of proximal humeral fractures with unstable medial column: a finite element study and clinical practice. Medicine. 2015; 94(41).
- 10. Agha RA, Borrelli MR, Farwana R, Koshy K, Fowler AJ, Orgill DP. The PRO-CESS 2018 statement: updating consensus preferred reporting Of CasE series in surgery (PROCESS) guidelines. Int J Surg. 2018;60:279–82.
- Agudelo J, Schürmann M, Stahel P, Helwig P, Morgan SJ, Zechel W, Bahrs C, Parekh A, Ziran B, Williams A, et al. Analysis of efficacy and failure in proximal humerus fractures treated with locking plates. J Orthop Trauma. 2007;21(10):676–81.
- Jung WB, Moon ES, Kim SK, Kovacevic D, Kim MS. Does medial support decrease major complications of unstable proximal humerus fractures treated with locking plate? BMC Musculoskelet Disord. 2013;14:102.
- Sproul RC, Iyengar JJ, Devcic Z, Feeley BT. A systematic review of locking plate fixation of proximal humerus fractures. Injury. 2011;42(4):408–13.
- Meier RA, Messmer P, Regazzoni P, Rothfischer W, Gross T. Unexpected high complication rate following internal fixation of unstable proximal humerus fractures with an angled blade plate. J Orthop Trauma. 2006;20(4):253–60.
- Fankhauser F, Boldin C, Schippinger G, Haunschmid C, Szyszkowitz R. A new locking plate for unstable fractures of the proximal humerus. Clin Orthop Relat Res. 2005;430:176–81.
- Krappinger D, Bizzotto N, Riedmann S, Kammerlander C, Hengg C, Kralinger FS. Predicting failure after surgical fixation of proximal humerus fractures. Injury. 2011;42(11):1283–8.
- Osterhoff G, Ossendorf C, Wanner GA, Simmen HP, Werner CM. The calcar screw in angular stable plate fixation of proximal humeral fractures–a case study. J Orthop Surg Res. 2011;6:50.
- Bai L, Fu Z, An S, Zhang P, Zhang D, Jiang B. Effect of calcar screw use in surgical neck fractures of the proximal humerus with unstable medial support: a biomechanical study. J Orthop Trauma. 2014;28(8):452–7.

- Goulet JA, Senunas LE, DeSilva GL, Greenfield ML. Autogenous iliac crest bone graft. Complications and functional assessment. Clin Orthop Relat Res. 1997;339:76–81.
- Zhu L, Liu Y, Yang Z, Li H, Wang J, Zhao C, Chen X, Zhang Y. Locking plate fixation combined with iliac crest bone autologous graft for proximal humerus comminuted fracture. Chin Med J. 2014;127(9):1672–6.
- He Y, He J, Wang F, Zhou D, Wang Y, Wang B, Xu S. Application of additional medial plate in treatment of proximal humeral fractures with unstable medial column: a finite element study and clinical practice. Medicine (Baltimore). 2015;94(41):e1775.
- Gardner MJ, Boraiah S, Helfet DL, Lorich DG. Indirect medial reduction and strut support of proximal humerus fractures using an endosteal implant. J Orthop Trauma. 2008;22(3):195–200.
- 23. Chen H, Yin P, Wang S, Li J, Zhang L, Khan K, Zhang L, Tang P. The augment of the stability in locking compression plate with intramedullary fibular allograft for proximal humerus fractures in elderly people. BioMed Res Int. 2018;2018:3130625.
- Neviaser AS, Hettrich CM, Beamer BS, Dines JS, Lorich DG. Endosteal strut augment reduces complications associated with proximal humeral locking plates. Clin Orthop Relat Res. 2011;469(12):3300–6.
- Hinds RM, Garner MR, Tran WH, Lazaro LE, Dines JS, Lorich DG. Geriatric proximal humeral fracture patients show similar clinical outcomes to non-geriatric patients after osteosynthesis with endosteal fibular strut allograft augmentation. J Shoulder Elbow Surg. 2015;24(6):889–96.
- Russo R, Cautiero F, Ciccarelli M, Vernaglia Lombardi L. Reconstruction of unstable, complex proximal humeral fractures with the da Vinci cage: surgical technique and outcome at 2 to 6 years. J Shoulder Elbow Surg. 2013;22(3):422–31.
- Russo R, D'Auria D, Ciccarelli M, Della Rotonda G, D'Elia G, Siciliano B. Triangular block bridge method for surgical treatment of complex proximal humeral fractures: theoretical concept, surgical technique and clinical results. Injury. 2017;48(Suppl 3):S12-s19.
- Della Rotonda G, Guastafierro A, Viglione S, Russo F, Coscione AV, Ciccarelli M, Russo R. Analysis of early and late clinical and radiologic complications of proximal humeral fractures using open reduction, internal fixation, and intramedullary titanium cage augmentation. J Shoulder Elbow Surg. 2020;29(9):1843–51.
- Blonna D, Assom M, Bellato E, Pisanu G, Greco V, Marmotti A, Rossi R. Outcomes of 188 proximal humeral fractures treated with a dedicated external fixator with follow-up ranging from 2 to 12 years. J Bone Joint Surg Am. 2019;101(18):1654–61.
- Greenwald AS, Boden SD, Goldberg VM, Khan Y, Laurencin CT, Rosier RN. Bone-graft substitutes: facts, fictions, and applications. J Bone Joint Surg Am. 2001;83-A(Suppl 2 pt 2):98–103.
- Li J, Li Z, Wang M, Zhang H, Liang Y, Zhang W. Fixation augmentation using titanium cage packing with xenograft in the treatment of tibial plateau fractures. Injury. 2020;51(2):490–6.
- Gunther KP, Scharf HP, Pesch HJ, Puhl W. Integration properties of bone substitute materials. Experimental studies on animals. Der Orthopade. 1998;27(2):105–17.

# **Publisher's Note**

Springer Nature remains neutral with regard to jurisdictional claims in published maps and institutional affiliations.