# **CASE REPORT**

# **Open Access**



# Early gastric cancer with an Adachi type VI (group 26) vascular anomaly diagnosed preoperatively and treated by laparoscopic surgery: a case report

Takayoshi Kishino<sup>\*</sup> , Kensuke Kumamoto, Akihiro Kondo, Seiji Noge, Yasuhisa Ando, Jun Uemura, Hironobu Suto, Eisuke Asano, Minoru Oshima, Hisashi Usuki, Keiichi Okano and Yasuyuki Suzuki

## Abstract

**Background:** It is important to understand the branching pattern of the celiac artery for a safe surgery. Various branching anomalies of the celiac artery were classified by Adachi in 1928. In Adachi's classification, type VI (group 26) is a rare anatomical anomaly (0.4%) that requires care when carrying out a surgery in gastric cancer patients with this anomaly. Herein, we reported a case treated successfully with laparoscopic distal gastrectomy with D1+ lymph node dissection for early gastric cancer.

**Case presentation:** An 84-year-old female was referred to our division for an additional surgical treatment for early gastric cancer that was resected by endoscopic submucosal dissection. A three-dimensional computed tomography angiography revealed an angioplany of the common hepatic artery branching from the left gastric artery. According to Adachi's classification, the anomaly of this patient corresponded to type VI (group 26). Preoperative anatomical information of this rare anomaly helped us to safely perform a laparoscopic distal gastrectomy and lymph node dissection with common hepatic artery preservation. The patient had an uneventful postoperative course and was discharged on postoperative day 11.

**Conclusions:** We consider that Group 26 anomalies require the most precise anatomical understanding among Adachi classification type VIs, since it affects hepatic blood flow and can cause serious complications. In this time, we reported a successful case to perform laparoscopic distal gastrectomy with safety and accuracy by preoperative understanding of the precise vascular anatomy.

Keywords: Gastric cancer, Laparoscopic distal gastrectomy, Adachi classification, Adachi type VI, Vascular anomaly

# Background

Gastric cancer is one of the most common malignant diseases worldwide and remains the second leading cause of cancer-related deaths in the world [1]. The standard surgical procedure for patients with resectable gastric cancer is gastrectomy with lymph node dissection. The

\*Correspondence: tkishino@med.kagawa-u.ac.jp Department of Gastroenterological Surgery, Faculty of Medicine, Kagawa University, 1750-1 Ikenobe, Miki-cho, Kita-gun, Kagawa 761-0793, Japan JCOG0912 clinical trial confirmed that laparoscopic distal gastrectomy for early gastric cancer patients had similar adverse events and short-term clinical outcomes to open distal gastrectomy; this method has been widely accepted in Japan [2]. It is important to understand the branching patterns of the celiac artery for surgical safety. Adachi classified the anatomical variations of the celiac artery into 6 types and 28 groups [3]. In Adachi type VI, the common hepatic artery is absent in the superior edge of the pancreas, and its frequency is approximately 2%



© The Author(s) 2021. **Open Access** This article is licensed under a Creative Commons Attribution 4.0 International License, which permits use, sharing, adaptation, distribution and reproduction in any medium or format, as long as you give appropriate credit to the original author(s) and the source, provide a link to the Creative Commons licence, and indicate if changes were made. The images or other third party material in this article are included in the article's Creative Commons licence, unless indicated otherwise in a credit line to the material. If material is not included in the article's Creative Commons licence and your intended use is not permitted by statutory regulation or exceeds the permitted use, you will need to obtain permission directly from the copyright holder. To view a copy of this licence, visit http://creativecommons.org/licenses/by/4.0/. The Creative Commons Public Domain Dedication waiver (http://creativecommons.org/publicdomain/zero/1.0/) applies to the data made available in this article, unless otherwise stated in a credit line to the data.

[3]. Additionally, in group 26, the common hepatic artery branches from the left gastric artery, and the frequency is approximately 0.4% [3]. We herein reported a rare vascular anatomical anomaly case, Adachi type VI (group 26), in a gastric cancer patient who was treated with laparoscopic surgery.

## **Case presentation**

An 84-year-old female was referred to our hospital for the management of an early gastric cancer. Esophagogastroduodenoscopy showed an 18 mm depression lesion on the posterior wall of the lesser curvature of the middle third of the stomach. Examination of biopsy specimens revealed a moderately to poorly differentiated adenocarcinoma. Clinical diagnosis of the tumor invasion was mucosal layer. Then, the tumor was endoscopically resected with the endoscopic submucosal dissection (ESD). The pathological results revealed that the tumor was 32 mm in diameter with submucosal and vascular invasion; thus, there was need for an additional surgical treatment. Contrast-enhanced multidetector-row computed tomography (MDCT) showed no lymph node swelling and no metastasis in other organs. A preoperative diagnosis of stage I gastric cancer was made (8th UICC-TNM classification). Three-dimensional CT (3-D CT) angiography also revealed angioplany of the ectopia common hepatic artery branch of the left gastric artery. According to Adachi's classification, the anomaly corresponded to type VI (group 26) (Fig. 1).

Laparoscopic distal gastrectomy with suprapancreatic lymph node dissection and common hepatic artery preservation was performed based on the vascular anatomical anomaly. First, the right and left greater omentum and lymph nodes were dissected along the gastroepiploic artery and infrapyloric vessels, and the duodenum was transected using an endoscopic linear stapler. After that, suprapancreatic lymph node dissection was done. The lesser omentum was divided with precautions taken for preservation of the common hepatic artery. At the right of the left gastric artery, the adipose tissue containing suprapancreatic lymph nodes (#8a) was dissected along the pancreas, together with the right gastric artery. The anterior superficial tissue of the left gastric artery was divided like a double door and the left gastric artery encircled (Fig. 2a). The tissue was separated to the distal side of the left gastric artery, and the gastric branch from the left gastric artery was dissected (Fig. 2b). The tissue containing stations 8a, 9, and 7 was removed along the right diaphragmatic crus. After lymph node dissection along the lesser curvature, the stomach was divided on the proximal side of the ESD scar using an endoscopic linear stapler. The excised specimen was removed through the extension of the umbilical port wound. A Roux-en-Y reconstruction was performed. The operation time was 443 min with minimal blood loss. The patient was discharged on postoperative day 11 after an uneventful postoperative course. The pathological examination revealed that there was no residual tumor and no lymph

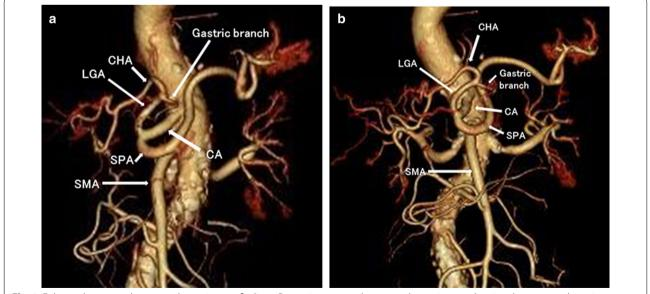

**Fig. 1** Enhanced computed tomography angiogram findings. Dynamic computed tomography angiogram showing the common hepatic artery branch from the left gastric artery. *CHA* common hepatic artery, *LGA* left gastric artery, *SPA* splenic artery, *SMA* superior mesenteric artery, *CA* celiac artery

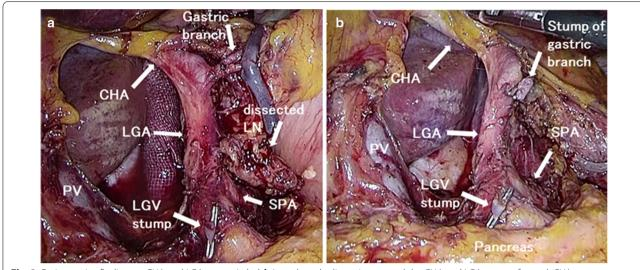

Fig. 2 Perioperative findings. a CHA and LGA are encircled, b Lymph node dissection around the CHA and LGA was performed. CHA common hepatic artery, LGA left gastric artery, PV portal vein, SPA splenic artery, LGV left gastric vein

node metastasis in the resected specimen (pT1bN0M0 pStage IA).

## **Discussion and conclusions**

We reported a rare vascular anatomical anomaly case, Adachi type VI (group 26), in a gastric cancer patient who was treated with laparoscopic surgery.

In gastric cancer surgery, a preoperative understanding of the precise vascular anatomy is important to perform surgery with safety and accuracy. It is especially important to understand the anatomy of the common hepatic artery, the left gastric artery, and the splenic artery originating from the celiac artery for suprapancreatic lymph node dissection. An anomaly of these arteries is found in about half of all cases [3]. Adachi classified the anatomy of these three arteries originating from the celiac artery and the superior mesenteric artery into 6 types and 28 groups by analysis of 252 autopsy cases (Fig. 3) [3]. Adachi type I is a major type anatomy, and its frequency is approximately 87.7%. Among the Adachi type I, group 1 is a textbook anatomy, and its frequency is 55.6%. The common hepatic artery at the superior edge of the pancreas was absent in this case; thus, was classified as Adachi type VI. Furthermore, Adachi type VI was classified into 6 subgroups (Fig. 4). The hepatic perfusion comes from the superior mesenteric artery in Adachi type VI, except for group 26. In group 26 only, hepatic perfusion is ensured by the accessory hepatic artery, and the frequency of group 26 is approximately 0.4%. On the other hand, Michels classified the anatomy of the hepatic artery into 10 types [4]. This classification is based on only the liver blood supply. This is the main difference between both classifications. According to Michels's classification, our case was a type X, which is also rare, at 0.5%.

In this anomaly, the common hepatic artery is absent on the ventral side of the portal vein. Therefore, scrupulous care is required when performing a suprapancreatic lymph node dissection in order to not injure the portal vein. Furthermore, the common hepatic artery in the lesser omentum should be preserved. Therefore, in group 26, it is important to understand that, the common hepatic artery branches from the left gastric artery, and the hepatic perfusion is not supplied from the superior mesenteric artery before operation. In our case, preoperative 3-D CT angiography identified an Adachi type VI and group 26 anomaly, and enabled confident completion of the surgery.

Few institutions perform 3-D CT angiography before gastric cancer surgery. In our institute, 3-D CT angiography is not performed routinely. If a vascular anomaly is suspected on contrast-enhanced MDCT scan, we performed additional 3-D CT angiography. Therefore, it's possible that the left gastric artery could be divided at the root without knowledge. In Japan, 3 gastric cancer cases with an Adachi type VI and group 26 anomaly have been reported (Table 1) [5–7]. In 1 of the 4 cases, including our case, the vascular anomaly was not identified prior to surgery, and the left gastric artery was divided at the root [6]. The postoperative course of the case was uneventful, since the blood supply formed a pancreaticoduodenal arcade. However, it's possible that liver necrosis or death might result from division of the artery. The accessory left hepatic artery (ALHA) arises from the left gastric

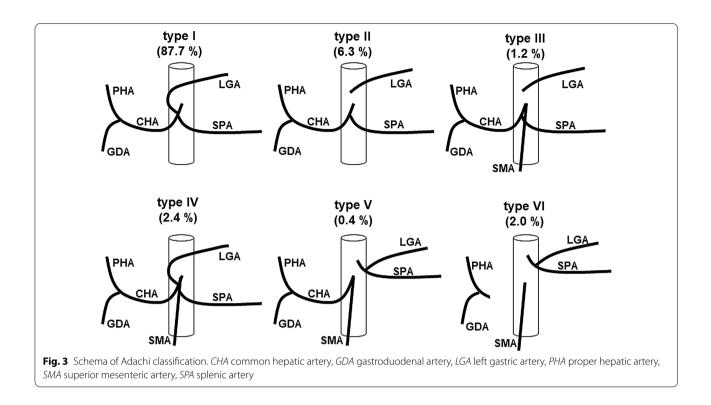

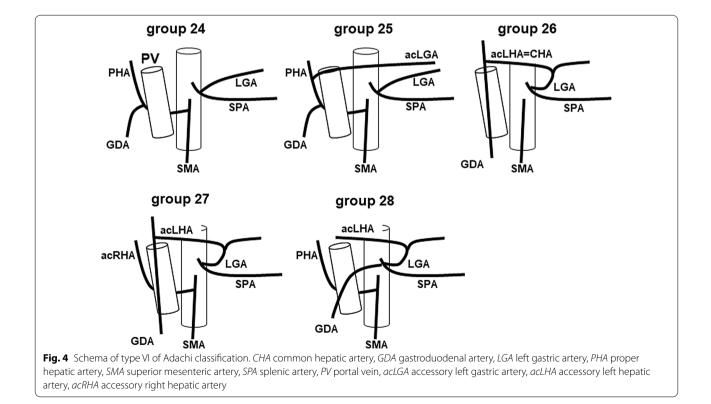

Case	Case Author	Reported year Age Sex Preoperative Examination detection	Age	Sex	Preoperative detection		Adachi classification	cation	Procedure	Procedure Lymph Bl node	Blood loss (ml) Operation Preservation time (min) of CHA	Operation time (min)	Preservation of CHA	Postoperative morbidity
							Type Group	Group		dissection				
-	Goto et al	2016	76	ш	0	Dynamic CT (3D) VI		26	DG	D2	20	353	0	None
2	Kiyokawa et al 2014	2014	76	ш	×	Enhanced CT	>	26	DG	Unknown	30	451	×	None
m	Satou et al	2012	73	Σ	0	MDCT (3D)	>	26	RADG	D1+	284	433	0	None
4	Our case	2020	84	ш	0	MDCT (3D)	>	26	DG	D1+	0	443	0	None
LDG la	Iparoscopic distal g	astrectomy, LTG lapa	roscop	ic total	gastrectomy, RAD	DG laparoscopic distal gastrectomy, LTG laparoscopic total gastrectomy, RADG robot-assisted distal gastrectomy	l gastrect	omy						

artery and is a common anomaly found in 13.5% of cases [8]. An ALHA can be classified as either a "replaced" artery or an "accessory" artery. The division of a replaced left hepatic artery might induce transient liver dysfunction during the early postoperative period [9, 10], and lethal complications have been reported, including liver necrosis and death caused by division of the artery [9]. Therefore, the common hepatic artery branch of the left gastric artery should be preserved in gastric cancer cases with an Adachi type VI and group 26 anomaly. The procedure for preserving the common hepatic artery is the same technique used for preserving the ALHA [11].

We consider that Group 26 anomalies require the most precise anatomical understanding among Adachi classification type VIs, since it affects hepatic blood flow and can cause serious complications. In this time, we reported a successful case to perform laparoscopic distal gastrectomy with safety and accuracy by preoperative understanding of the precise vascular anatomy.

#### Abbreviations

ESD: Endoscopic submucosal dissection; CT: Computed tomography; MDCT: Multidetector-row computed tomography; 3-D CT: Three-dimensional computed tomography; UICC: Union for International Cancer Control.

#### Acknowledgements

We would like to thank Editage (www.editage.com) for English language editing.

#### Authors' contributions

TK, JU, and SN participated in the surgery of this case. TK and KK drafted this manuscript. AK, YA, HS, EA, MO, HU, KO, and YS reviewed and edited the manuscript. All authors approved the final version of the manuscript.

#### Funding

None of authors received any funding.

#### Availability of data and materials

All data generated or analyzed during this study are included in this published article.

# Ethics approval and consent to participate

Not applicable.

## **Consent for publication**

Written informed consent was obtained from the patient for publication of this case report and accompanying images.

#### **Competing interests**

The authors declare that they have no conflict of interest.

Received: 23 September 2020 Accepted: 14 February 2021 Published online: 23 February 2021

#### References

- Bray F, Ferlay J, Soerjomataram I, Siegel RL, Torre LA, Jemal A. Global cancer statistics 2018: GLOBOCAN estimates of incidence and mortality worldwide for 36 cancers in 185 countries. CA Cancer J Clin. 2018;68(6):394–424.
- Katai H, Mizusawa J, Katayama H, Morita S, Yamada T, Bando E, Ito S, Takagi M, Takagane A, Teshima S, et al. Survival outcomes after laparoscopy-assisted distal gastrectomy versus open distal gastrectomy with nodal dissection for clinical stage IA or IB gastric cancer (JCOG0912): a multicentre, non-inferiority, phase 3 randomised controlled trial. Lancet Gastroenterol Hepatol. 2020;5(2):142–51.
- Adachi B, Hasebe K, Kyoto Teikoku D. Kenkyusha, History of Medicine C. Paul Kligfield C: Das Arteriensystem der Japaner; 1928.
- Michels NA. Blood supply and anatomy of the upper abdominal organs: with a descriptive Atlas. New York: Lippincott; 1955.
- Sato H, Shimada M, Kurita N, Morine Y, Yoshikawa K, Inaba K, Uyama I. Robot-assisted distal gastrectomy using the da Vinci Surgical System. SHIKOKU ACTA MEDICA. 2012;68(1–2):53–8.
- Kiyokawa T, Nunobe S, Hiki N, Honda M, Tanaka Y, Yamagichi T. A case of laparoscopic distal gastrectomy in a patient with the common hepatic artery diverging from the left gastric artery. J Jpn Soc Endosc Surg. 2014;19(1):73–7.
- Goto H, Yasuda T, Oshikiri T, Imanishi T, Yamashita H, Oyama M, Kakinoki K, Ohara T, Sendo H, Fujino Y, et al. Successful laparoscopic distal gastrectomy with D2 lymph node dissection preserving the common hepatic artery branched from the left gastric artery for advanced gastric cancer with an Adachi type VI (group 26) vascular anomaly. Surg Case Rep. 2016;2(1):55.
- Cirocchi R, D'Andrea V, Amato B, Renzi C, Henry BM, Tomaszewski KA, Gioia S, Lancia M, Artico M, Randolph J. Aberrant left hepatic arteries arising from left gastric arteries and their clinical importance. Surgeon. 2020;18(2):100–12.
- Lurie AS. The significance of the variant left accessory hepatic artery in surgery for proximal gastric cancer. Arch Surg (Chicago, Ill: 1960). 1987;122(6):725–8.
- Okano S, Sawai K, Taniguchi H, Takahashi T. Aberrant left hepatic artery arising from the left gastric artery and liver function after radical gastrectomy for gastric cancer. World J Surg. 1993;17(1):70–3.
- Oki E, Sakaguchi Y, Hiroshige S, Kusumoto T, Kakeji Y, Maehara Y. Preservation of an aberrant hepatic artery arising from the left gastric artery during laparoscopic gastrectomy for gastric cancer. J Am Coll Surg. 2011;212(5):e25-27.

### **Publisher's Note**

Springer Nature remains neutral with regard to jurisdictional claims in published maps and institutional affiliations.

#### Ready to submit your research? Choose BMC and benefit from:

- fast, convenient online submission
- thorough peer review by experienced researchers in your field
- rapid publication on acceptance
- support for research data, including large and complex data types
- gold Open Access which fosters wider collaboration and increased citations
- maximum visibility for your research: over 100M website views per year

#### At BMC, research is always in progress.

Learn more biomedcentral.com/submissions

