RESEARCH ARTICLE

Effect comparison of three different types of transanal drainage tubes after anterior resection for rectal cancer

Yun Luo¹, Chang-Kang Zhu¹, Ding-Quan Wu¹, Liang-Bi Zhou¹ and Chong-Shu Wang^{2*}

Abstract

Background: Anastomotic leakage (AL) is one of the most severe early complications after rectal cancer surgery. Many studies and meta-analysis results show that the indentation of transanal drainage tubes (TDT) can prevent and reduce the incidence of AL. However, the size and material of drainage tubes are rarely reported. Herein, we compare the effect of three kinds of TDT and analyze the use of TDT material and size to prevent AL, which may better prevent the occurrence of AL.

Methods: The clinical data of 182 patients who underwent laparoscopic anterior resection of rectal cancer were retrospectively analyzed between January 2016 and March 2019. According to the types of indwelling TDT after the operation, they were divided into Fr32 silicone tubes (81 cases), Fr24 silicone tubes (54 cases), Fr24 latex tubes (47 cases). The first drainage, exhaust, defecation, abdominal distension and anastomotic leakage of the patients with three different types of TDT were compared.

Results: There was no significant difference in the degree of first exhaust, abdominal distension and anastomotic leakage among three different types of TDT; the time of first drainage and defecation of the Fr32 silicone tube was significantly earlier than that of Fr24 silicone tube and Fr24 latex tube.

Conclusion: The drainage effect of the Fr32 silicone tube is better than that of Fr24 silicone tube and Fr24 latex tube after anterior resection for rectal cancer, Fr32 silicone may better prevent the occurrence of AL, but randomized controlled studies are needed.

Keywords: Transanal drainage tube, Anastomotic leakage, Rectal cancer

Background

Rectal cancer is one of the most common malignant tumors in China, accounting for 60-70% of colorectal cancer [1]. Moreover, the low rectal cancer accounts for 60-75% of rectal cancer [2]. With the promotion of the concept of total mesorectal excision (TME), the development of laparoscopic surgery techniques, and the application of related anastomotic instruments, the anus-

* Correspondence: chongs-wang@163.com

BMC

²Department of Surgery, Colorectal Cancer Center, Nanchong Oriental Hospital, Nanchong, Sichuan Province, China

In 1997, Klein et al. proposed that TDT is an effective method to prevent the AL [7]. Many prospective studies and meta-analysis results show that the indentation of TDT can prevent and reduce the incidence of

cations, which are controversial [6].

preserving rate of patients with low and medium rectal

cancer continues to increase. However, AL is one of the

most severe early complications after the operation, with an incidence of $1.3\% \sim 23.0\%$ reported in the literature

[3–5]. Proximal colon or ileum stoma is the most com-

monly used method of prevention and treatment, but it

requires secondary surgeries and produces many compli-

which permits use, sharing, adaptation, distribution and reproduction in any medium or format, as long as you give appropriate credit to the original author(s) and the source, provide a link to the Creative Commons licence, and indicate if changes were made. The images or other third party material in this article are included in the article's Creative Commons licence, unless indicated otherwise in a credit line to the material. If material is not included in the article's Creative Commons licence and your intended use is not permitted by statutory regulation or exceeds the permitted use, you will need to obtain permission directly from the copyright holder. To view a copy of this licence, visit http://creativecommons.org/licenses/by/4.0/. The Creative Commons Public Domain Dedication waiver (http://creativecommons.org/publicdomain/zero/1.0/) applies to the data made available in this article, unless otherwise stated in a credit line to the data.

© The Author(s), 2020 Open Access This article is licensed under a Creative Commons Attribution 4.0 International License.



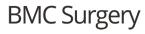



Full list of author information is available at the end of the article

anastomotic leakage [8–13]. Transanal tube placement to prevent AL has become a routine choice for surgeons in recent years, but there is no uniform type of TDT in clinical practice. In this study, 182 cases of anterior resection (AR) of rectal cancer were studied in our hospital from January 2016 to March 2019. In patients with Dixon operation, we analyzed the use of TDT material and size to prevent AL, and the summary report is as follows.

Methods

Patients and TDT

Retrospective data were collected from 182 patients who underwent anterior resection laparoscopic rectal cancer surgery between January 2016 and March 2019(approved by our hospital ethics committee), including 85 males and 97 females, aged 47-81 (62 ± 16.8) years. Among the indwelling TDT, there were 81 cases of Fr32 silicone tube, with a diameter of about 10.0 mm and a hard texture, which was not easy to fold, small or close, and mainly used for closed thoracic drainage tube. In 54 cases, the inner diameter of the Fr24 silicone tube was about 7.6 mm, which was soft and easy to fold, shrink or close, mainly used for abdominal drainage tube. Fr24 latex tubes were used in 47 cases, which of the internal diameter was about 7.6 mm, and it was flexible and relatively challenging to fold, shrink or close, mainly used for catheters or T tubes. Three different types of TDT was showed in Fig. 1 and Fig. 2a, b. The inner end of TDT was cut into "V", and the proximal end was cut into 3-4 side holes in different directions.

Case inclusion criteria

Inclusion criteria were as follows:(1) all patients were diagnosed as rectal cancer by colonoscopic biopsy before the operation, and CT or MRI found no distant metastasis; (2) standard total mesorectal excision anuspreserving operation was performed by the director of gastrointestinal surgery, the anastomosis tool used was American Johnson & Johnson Ethicon Intraluminal Circular Stapler, and all patients did not have preventive stoma; (3) TDT were placed on anastomotic stoma and detained for 5–7 days after the operation; (4) the operation time was between 2 and 4 h, and the duration of anesthesia was between 2.5 and 4.5 h; (5) none of these patients received preoperative chemotherapy or radiation therapy.

Case exclusion criteria

The criteria for excluding patients included: (1) diabetes mellitus, cardiovascular and cerebrovascular diseases, liver, kidney, lung and other primary diseases; (2) mental disorders; (3) re-abdominal surgery with severe intestinal adhesion; (4) preoperative anemia, low protein and severe malnutrition; (5) intraoperative bleeding of more than 400 ml, or intraoperative or postoperative blood transfusion; (6) Severe complications, infections, deterioration of the disease occurred within 12 h after the operation, or secondary surgery was needed for various reasons; (7) Postoperative analgesia lasted more than 72 h.

Definition of AL

The occurrence of AL should be considered as follows [14, 15, 1] persistent fever with unknown infection signs

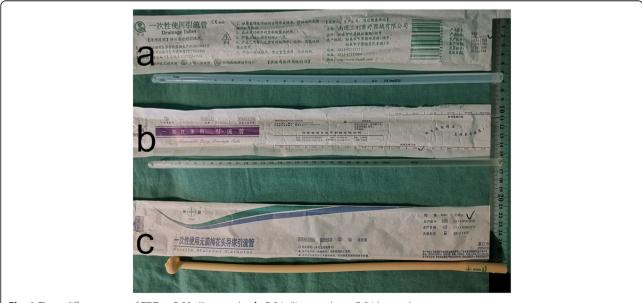

Fig. 1 Three different types of TDT, a: Fr32 silicone tube, b: Fr24 silicone tube, c: Fr24 latex tube

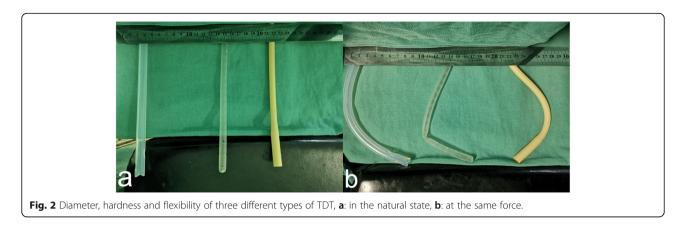

(no other infection focus); (2) turbid liquid or fecal or infectious pus, sometimes mixed with gas, was found in the drainage fluid of abdominal cavity or presacral drainage tube; (3) patients had signs of peritonitis, and digital rectal examination can touch the rectal anastomosis; (4) pelvic effusion or abscess or free gas can be found by ultrasound or CT examination, and contrast media can leak out of the leak or drain out of the abdominal drainage tube by digestive tract angiography.

Judgment of the first postoperative drainage, exhaust and defecation

Postoperative first drainage time: the time when the patient first drained liquid from TDT or anus after the operation, including intestinal fluid, exudate, blood and other liquids.

Postoperative first exhaust time: the patients themselves mainly determined the time of postoperative first exhaust.

Postoperative first defecation time: feces are seen in the TDT or excrement is discharged from the anus.

Criteria for abdominal distension

Patients with Postoperative abdominal distension score standard [16]: Grade 0 (0 score): no feeling of abdominal distension; Grade 1 (1 score): mild abdominal distension, slightly higher abdominal wall tension, does not affect rest and sleep; Grade 2 (2 scores): moderate abdominal distension, abdominal wall tension, affecting rest and sleep; Grade 3 (3 scores): severe abdominal distension, abdominal wall tension, cannot rest and sleep.

Statistical analysis

SPSS 21.0 statistical software was used for data analysis. The measurement data were analyzed by variance analysis and expressed in the form of mean + standard deviation. The counting data were compared by the chi-square test or Fisher's exact probability method for clinical characteristics in three different types of TDT. A value of P < 0.05 was considered statistically significant.

Results

Comparison of patient characteristics

There was no statistically significant difference in the general clinical data of patients with gender, age, tumor stage and complicated chronic diseases among the three different types of TDT. There was good comparability between the three groups, and those data are shown in Table 1.

Comparison of research indicators

There was no significant difference in the time of first exhaust and the scores of postoperative abdominal distensions among three different types of TDT. However, there was a significant difference in the time of the first drainage and defecation. The time of the first drainage and defecation of the Fr32 silicone tube was significantly earlier than that of the Fr24 silicone tube and the Fr24 latex tube, and it is shown in Table 2. The incidence of AL among the study subjects after rectal cancer surgery was 3.85%. Due to the small number of cases of AL, Fisher's exact probability method was used for comparison, and there was no statistically significant difference in the incidence of AL among the three different types of TDT, as shown in Table 3. The number of leaks might be too small to permit formal regression analysis.

Discussion

AL is one of the most severe postoperative complications of rectal cancer. At present, the main factors of AL are considered to be [17, 18]: male, old age, obesity, diabetes, smoking, steroid use, preoperative chemoradiotherapy and intestinal preparation, intraoperative contamination, tumor stage and location, microcirculation disorder, anastomotic tension, operation time and bleeding, etc. Some risk factors of AL can be avoided by strengthening perioperative management, perfecting preoperative preparation, improving the general condition of patients, fine intraoperative operation, protecting the blood supply of anastomosis, and reducing the tension of anastomosis, etc. Despite utilizing these treatments,

Characteristics	Fr32 silicone tube($n = 81$)	Fr24 silicone tube(<i>n</i> = 54)	Fr24 latex tubes($n = 47$)	χ^2 value	P value
Gender				0.284	0.868
Male	45 (55.56)	30 (55.56)	24 (51.06)		
Female	36 (44.44)	24 (44.44)	23 (48.94)		
Age (years)				3.916	0.141
<60	30 (37.04)	15 (38.46)	25 (53.19)		
≥60	51 (62.96)	39 (61.54)	22 (46.81)		
Hemoglobin(g/ L)				0.513	0.774
≤90	12 (14.81)	8 (14.81)	5 (10.64)		
> 90	69 (85.19)	46 (85.19)	42 (89.36)		
Albumin (g/ L)				0.369	0.820
≤30	8 (9.88)	7 (12.96)	6 (12.77)		
> 30	73 (90.12)	47 (87.04)	41 (87.23)		
Chronic diseases (diabetes, etc.)				3.328	0.189
Yes	35 (43.21)	15 (38.46)	17 (36.17)		
No	46 (56.79)	39 (61.54)	30 (63.83)		
Tumor diameter (cm)				1.190	0.385
≤ 3	28 (34.57)	14 (25.93)	18 (38.30)		
>3	53 (65.43)	40 (74.07)	29 (61.70)		
Anastomotic level (cm)				1.373	0.503
≤ 5	19 (23.46)	16 (29.63)	10 (21.28)		
>5	62 (76.54)	36 (70.37)	37 (78.72)		
Tumor stage				0.362	0.849
T1-2	17 (20.99)	10 (18.52)	8 (17.02)		
T3-4	64 (79.01)	44 (81.48)	39 (82.98)		
Regional lymph nodes				1.863	0.394
N0-1	58 (71.60)	43 (79.63)	32 (68.09)		
N2	23 (28.40)	11 (20.37)	15 (31.91)		

Table 1 clinical characteristics of patients [case (%)]

AL may still occur. Proximal enterostomy can reduce the incidence of anastomotic leakage in high-risk patients. However, it requires the second operation for reimbursement, which not only brings inconvenience to the postoperative life of patients but also increases the pain of the second operation. Many studies have suggested that TDT is effective in reducing AL [8–13, 19– 22]. In recent years, it has become a routine practice to retain TDT to prevent AL after the operation. TDT is routinely used in our institution.

Endoluminal pressure is presumed to be associated with AL [23]. TDT can continuously discharge fluid, gas and feces from the proximal large intestine to reduce endoluminal pressure and contamination of the anastomotic site; TDT can also continue to dilate the anus, relieve the closure of the anus, reduce the anastomotic

Table 2 comparison of drainage, exhaust, defecation and abdominal distention in three different types of $TDT(-x \pm s)$.

Variables $Fr32$ silicone tube $(n = 81)$ $Fr24$ silicone tube $(n = 54)$ $Fr24$ latex tube $(n = 47)$ First drainage time (hours) 3.35 ± 1.42 4.50 ± 1.85 4.34 ± 1.59 Final description of the second se		
	F value	P value
	10.318	0.000
First exhaust time (days) 3.16 ± 0.98 3.37 ± 1.00 3.34 ± 1.20	0.798	0.452
First defecation time (days) 3.47 ± 0.79 4.13 ± 0.80 4.11 ± 0.84	14.557	0.000
abdominal distension (score) 0.88 ± 0.66 0.91 ± 0.62 0.87 ± 0.74	0.450	0.956

types	anastomotic leakage	No anastomotic leakage	P value	
Fr32 silicone tube	1 (1.23)	80 (99.77)	0.301	
Fr24 silicone tube	3 (5.56)	51 (94.44)		
Fr32 silicone tube	1 (1.23)	80 (99.77)	0.140	
Fr24 latex tubes	3 (6.38)	44 (93.62)		
Fr24 silicone tube Fr24 latex tubes	3 (5.56) 3 (6.38)	51 (94.44) 44 (93.62)	1.000	

Table 3 comparison of AL in three different types of TDT [case (%)]

tension, and increase the blood supply of the anastomosis. TDT can also stimulate the anal sphincter and the peripheral nerves in the rectal wall, promoting the recovery of intestinal peristalsis [9]. Therefore, TDT can prevent and reduce rectal AL. However, we find that the size and material of the drainage tube are rarely reported in literature [24–26].

Although our results showed no difference in AL of three different types of anal drainage tubes, the AL of the Fr32 silicone tube was significantly lower than that of the Fr24 latex tubes and the Fr24 silicone tubes (1.23% vs. 5.56% vs. 6.38%). In addition, the time of first drainage and defecation with Fr32 silicone tube after rectal cancer surgery was significantly earlier than that with Fr24 silicone tube and Fr24 latex tube. The results showed that the drainage effect of Fr32 silicone tube was better than that of Fr24 silicone tube and Fr24 latex tube. We think that this may reduce the incidence of AL. The characteristics of the three TDT are analyzed as follows: the Fr32 silicone tube has a larger diameter and is not easy to bend and fold, preventing blood clots and stool from blocking the lumen. In addition, the material of Fr32 silicone tube is flexible, which ensures that it is not prone to distortion and obstruction after compression, so it achieves a good effect of smooth drainage. This is consistent with the results reported in relevant literature that larger TDT is superior to ordinary small diameter drainage tubes [17, 18, 20]. The Fr24 silicone tube has a thin wall and soft texture, and its lumen is easy to fold, become smaller or close, so it cannot achieve the role of adequate drainage. The Fr24 latex tube is mainly made of latex, because of its strong irritability, it is easy to be wrapped by omentum and other tissues and block the lumen in a short time, thus affecting the drainage effect. In clinical practice, It is often used for T-tube drainage of a common bile duct. On the contrary, the silicone tube is almost non-irritating and is not easily encapsulated and blocked by tissue, which is conducive to unobstructed drainage.

The use of TDT also has some common disadvantages, such as anus discomfort symptoms, soreness of the perianal skin, etc. In addition, TDT can make early out-of-bed activities inconvenient for patients, which may increase patients' bedtime and increase the risk of thrombosis [12], and it even reported that TDT may have association with bowel perforation [12, 22]. Is it possible that TDT is too deep or the diameter of the tube is too large? The compression of the intestinal wall leads to ischemia and necrosis of the intestinal mucosa, leading to intestinal perforation. These aspects deserve further study. However, in our study, Fr32 silicone tube with a diameter of 10 mm was safe and effective, and no case of intestinal perforation caused by TDT was found.

Some limitations of this study should be mentioned. Our study has several limitations. First of all, it is a retrospective study in a consecutive series of selected patients. It's not a randomized controlled study. Furthermore, we did not evaluate intraluminal pressure in patients with three different types of TDT. Finally, we could not compare the drainage effect of the silicone tube and latex tube under the same size of Fr32 after anterior resection for rectal cancer. These are studies that need further investigation.

Conclusions

The drainage effect of Fr32 silicone tube is better than that of Fr24 silicone tube and Fr24 latex tube after anterior resection for rectal cancer. Fr32 silicone may better prevent the occurrence of AL, but randomized controlled studies are needed.

Abbreviations

AL: Anastomotic leakage; TDT: Transanal drainage tubes; CT: Computerized tomography; MRI: Magnetic resonance imaging

Acknowledgements

We are very grateful to Xiao-xia Fu, an English teacher, for her help in the revision of the English language in the manuscript.

Authors' contributions

YL and CSW contributed to the conception and design, and YL wrote this article. CKZ did the analysis and the interpretation. DQW and LBZ collected the data. All authors have read and approved the manuscript.

Funding

There is no funding.

Availability of data and materials

The datasets used during the current study are available from the corresponding author on reasonable request.

Ethics approval and consent to participate

The study approved by the ethics committee of Beibei Traditional Chinese Medical Hospital. All patients were fully informed about the research and signed a written informed consent.

Consent for publication

Not applicable.

Competing interests

The authors declare that they have no competing interests.

Author details

¹Department of General Surgery, Beibei Traditional Chinese Medical Hospital, Chongqing, China. ²Department of Surgery, Colorectal Cancer Center, Nanchong Oriental Hospital, Nanchong, Sichuan Province, China.

Received: 9 February 2020 Accepted: 5 July 2020 Published online: 25 July 2020

References

- Zhang Q, Chen QM, Wang XS. Application of prophylactic ileostomy in low rectal cancer. Chin J Gastrointest Surg. 2016;19(4):469–71.
- Huang JT, Wang SY, Zhang ZM. Quality control of laparoscopic surgery for rectal Cancer. J Laparosc Surgery. 2015;20(8):635–7.
- Kawada K, Hasegawa S, Hida K, Hirai K, Okoshi K, Nomura A, Kawamura J, Nagayama S, Sakai Y. Risk factors for anastomotic leakage after laparoscopic low anterior resection with DST anastomosis. Surg Endosc. 2014;28(10): 2988–95.
- Rullier E, Laurent C, Garrelon JL, Michel P, Saric J, Parneix M. Risk factors for anastomotic leakage after resection of rectal cancer. Brit J Surg. 1998;85(3): 355–8.
- Akiyoshi T, Ueno M, Fukunaga Y, Nagayama S, Fujimoto Y, Konishi T, Kuroyanagi H, Yamaguchi T. Incidence of and risk factors for anastomotic leakage after laparoscopic anterior resection with intracorporeal rectal transection and double-stapling technique anastomosis for rectal cancer. Am J Surg. 2011;202(3):259–64.
- Chi P, Huang S. Anastomotic leakage after rectal cancer surgery: classification and management. Chin J Gastrointest Surg. 2018;21(4):365–71.
- Klein P, Immler F, Sterk P, Schubert F. Secure anastomoses of the large intestine (especially with transanal drainage). Zbl Chir. 1997;122(7):528–34.
- 8. Adamova Z. Transanal tube as a means of prevention of anastomotic leakage after rectal cancer surgery. Visc Med. 2014;30(6):422–6.
- Xiao L, Zhang WB, Jiang PC, Bu XF, Yan Q, Li H, Zhang YJ, Yu F. Can transanal tube placement after anterior resection for rectal carcinoma reduce anastomotic leakage rate? A single-institution prospective randomized study. World J Surg. 2011;35(6):1367–77.
- Zhao WT, Li NN, He D, Feng JY. Transanal tube for the prevention of anastomotic leakage after rectal Cancer surgery: a systematic review and meta-analysis. World J Surg. 2017;41(1):267–76.
- Chen H, Cai HK, Tang YH. An updated meta-analysis of transanal drainage tube for prevention of anastomotic leak in anterior resection for rectal cancer. Surg Oncol. 2018;27(3):333–40.
- Goto S, Hida K, Kawada K, Okamura R, Hasegawa S, Kyogoku T, Ota S, Adachi Y, Sakai Y. Multicenter analysis of transanal tube placement for prevention of anastomotic leak after low anterior resection. J Surg Oncol. 2017;116(8):989–95.
- Shigeta K, Okabayashi K, Baba H, Hasegawa H, Tsuruta M, Yamafuji K, Kubochi K, Kitagawa Y. A meta-analysis of the use of a transanal drainage tube to prevent anastomotic leakage after anterior resection by doublestapling technique for rectal cancer. Surg Endosc. 2016;30(2):543–50.
- Yang CS, Choi GS, Park JS, Park SY, Kim HJ, Choi JI, Han KS. Rectal tube drainage reduces major anastomotic leakage after minimally invasive rectal cancer surgery. Color Dis. 2016;18(12):O445–52.
- Zhao WT, Hu FL, Li YY, Li HJ, Luo WM, Sun F. Use of a transanal drainage tube for prevention of anastomotic leakage and bleeding after anterior resection for rectal cancer. World J Surg. 2013;37(1):227–32.
- Tan J, He XY, Wei HQ, Liu XH. The effect of laparoscopic surgery on the recovery of gastrointestinal function after operation. Pract Clin Med. 2012; 13(4):105–6.
- 17. Tu XH, Zhang ZZ, Song JX, Chen SQ, Li CJ. Comparative study of largecalibre transanal tube usage after rectal cancer anterior resection for

prophylaxis of anastomotic leakage. Chin J Bases Clin Gen Surg. 2009;16(10): 830–3.

- Zhao S, Tong W. Role of transanal drainage tube in the prevention of anastomotic leakage after anterior resection for rectal cancer. Chin J Gastrointest Surg. 2016;19(6):714–7.
- Matsuda M, Tsuruta M, Hasegawa H, Okabayashi K, Kondo T, Shimada T, Yahagi M, Yoshikawa Y, Kitagawa Y. Transanal drainage tube placement to prevent anastomotic leakage following colorectal cancer surgery with double stapling reconstruction. Surg Today. 2016;46(5):613–20.
- Montemurro S, De Luca R, Caliandro C, Ruggieri E, Rucci A, Sciscio V, Ranaldo N, Federici A. Transanal tube NO COIL[®] after rectal cancer proctectomy. The "G. Paolo II" Cancer Centre experience. Tumori J. 2012; 98(5):607–14.
- Hidaka E, Ishida F, Mukai S, Nakahara K, Takayanagi D, Maeda C, Takehara Y, Tanaka JI, Kudo SE. Efficacy of transanal tube for prevention of anastomotic leakage following laparoscopic low anterior resection for rectal cancers: a retrospective cohort study in a single institution. Surg Endosc. 2015;29(4): 863–7.
- Nishigori H, Ito M, Nishizawa Y, Nishizawa Y, Kobayashi A, Sugito M, Saito N. Effectiveness of a transanal tube for the prevention of anastomotic leakage after rectal cancer surgery. World J Surg. 2014;38(7):1843–51.
- Ersoz H. Despite the effects of tension and intraluminal pressure, which suture technique is the Most appropriate for prevention of air leakage or anastomotic dehiscence in tracheal anastomoses in the short term? An experimental research on ex vivo model. Ann Thorac Cardiovas 2019, 12(6):1–5.
- 24. Carboni F, Valle M, Levi Sandri GB, Giofrè M, Federici O, Zazza S, Garofalo A. Transanal drainage tube: alternative option to defunctioning stoma in rectal cancer surgery? Transl Gastroenterol Hepatol. 2020;5:6.
- Shalaby M, Thabet W, Buonomo O, Lorenzo ND, Morshed M, Petrella G, Farid M, Sileri P. Transanal tube drainage as a conservative treatment for anastomotic leakage following a rectal resection. Annals of Coloproctology. 2018;34(6):317–21.
- Wang FG, Yan WM, Yan M, Song MM. Comparison of anastomotic leakage rate and reoperation rate between transanal tube placement and defunctioning stoma after anterior resection: a network meta-analysis of clinical data. Eur J Surg Onc. 2019;45(8):1301–9.

Publisher's Note

Springer Nature remains neutral with regard to jurisdictional claims in published maps and institutional affiliations.

Ready to submit your research? Choose BMC and benefit from:

- fast, convenient online submission
- thorough peer review by experienced researchers in your field
- rapid publication on acceptance
- support for research data, including large and complex data types
- gold Open Access which fosters wider collaboration and increased citations
- maximum visibility for your research: over 100M website views per year

At BMC, research is always in progress.

Learn more biomedcentral.com/submissions

