

CORRECTION

Open Access



Correction: Two cleft palate simulators of Furlow double-opposing Z- palatoplasty: a comparative study

Sadam Ahmed Elayah^{1,2}, Mohammed Qasem Al-Watary¹, Karim Ahmed Sakran¹, Yang Chao¹, Li Jingtao¹, Huang Hanyao¹, Yang Li^{1*} and Bing Shi^{1*}

Correction: BMC Surgery (2023) 23:1
<https://doi.org/10.1186/s12893-023-02201-5>

Following publication of the original article [1], the wrong figure appeared as Fig. 1.; the figure should have appeared as shown below.

The original article has been corrected.

Accepted: 27 November 2023
Published online: 02 January 2024

Reference

1. Elayah SA, Al-Watary MQ, Sakran KA, et al. Two cleft palate simulators of Furlow double-opposing Z- palatoplasty: a comparative study. *BMC Surg.* 2023;23:302. <https://doi.org/10.1186/s12893-023-02201-5>.

The original article can be found online at <https://doi.org/10.1186/s12893-023-02201-5>.

*Correspondence:

Yang Li
luciaya@163.com
Bing Shi
shibingcn@vip.sina.com

¹ State Key Laboratory of Oral Diseases & National Center for Stomatology & National Clinical Research Center for Oral Diseases, West China Hospital of Stomatology, Sichuan University, Chengdu 610041, China

² Department of Oral and Maxillofacial Surgery, Cleft Lip and Palate Center, Faculty of Dentistry, Jiblah University for Medical and Health Sciences, Ibb, Yemen



© The Author(s) 2023. **Open Access** This article is licensed under a Creative Commons Attribution 4.0 International License, which permits use, sharing, adaptation, distribution and reproduction in any medium or format, as long as you give appropriate credit to the original author(s) and the source, provide a link to the Creative Commons licence, and indicate if changes were made. The images or other third party material in this article are included in the article's Creative Commons licence, unless indicated otherwise in a credit line to the material. If material is not included in the article's Creative Commons licence and your intended use is not permitted by statutory regulation or exceeds the permitted use, you will need to obtain permission directly from the copyright holder. To view a copy of this licence, visit <http://creativecommons.org/licenses/by/4.0/>. The Creative Commons Public Domain Dedication waiver (<http://creativecommons.org/publicdomain/zero/1.0/>) applies to the data made available in this article, unless otherwise stated in a credit line to the data.

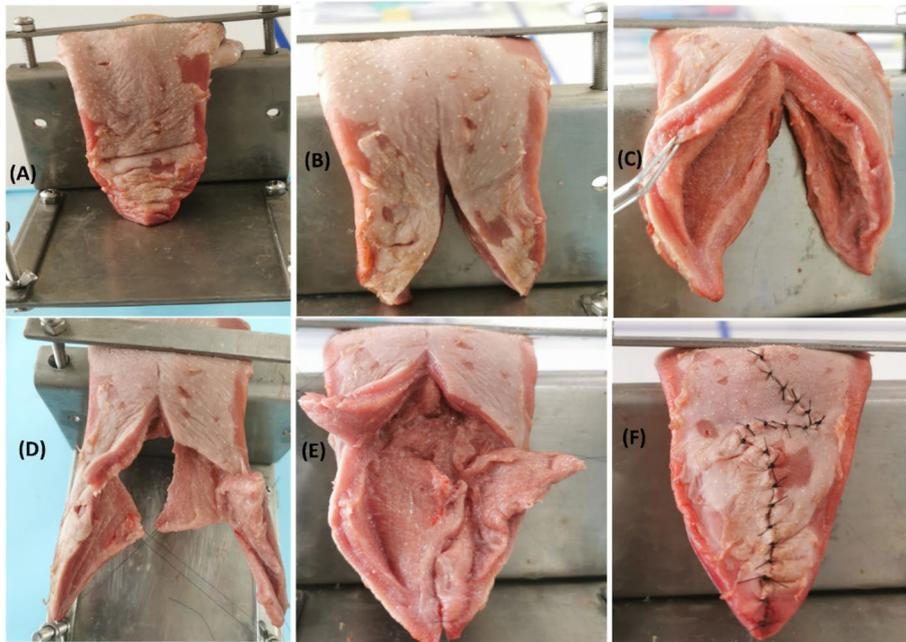

Fig. 1 The surgical procedure of double-opposing Z-plasty on porcine tongue; **(A & B)** The porcine tongue is fixated on the holder with being cut in the middle part. **(C)** To simulate the Nasal and oral layers separation. **(D)** To simulate the Z-plasty flaps, Preparation of two myomucosal flaps and two mucosal flaps. **(E)** Suturing of Nasal Z-plasty flap. **(F)** Suturing of Oral Z-plasty flap